

## Perkembangan Plasenta dan Pertumbuhan Janin pada Tikus Hamil yang Diinfeksi

### *Porphyromonas Gingivalis*

#### *Placental Development and Fetal Growth in Porphyromonas Gingivalis-Infected Pregnant Rats*

Banun Kusumawardani<sup>1</sup>, Yuliana MD Arina<sup>2</sup>, Azham Purwandhono<sup>3</sup>

<sup>1</sup>Department of Biomedical Sciences, Faculty of Dentistry, Universitas Jember, East Java-Indonesia, <sup>2</sup>Department of Periodontology, Faculty of Dentistry, Universitas Jember, East Java-Indonesia, <sup>3</sup>Department of Pathology, Faculty of Medicine, Universitas Jember, East Java-Indonesia

Corresponding : kusumawardani\_banun@yahoo.co.id

#### Abstract

Maternal *Porphyromonasgingivalis* infection on periodontal tissue can result in *Porphyromonasgingivalis* dissemination to umbilical cord. *Porphyromonas gingivalis* presumably gain access to the systemic circulation via local tissue inflammation, and may affect the placental development and the fetus itself. This study aimed to analyze the effect of periodontal infection with *Porphyromonas gingivalis* on placental development, and to determine its effect on fetal growth in a pregnant rat model. Female rats were infected with live-*Porphyromonas gingivalis* at concentration of  $2 \times 10^9$  cells/ml into subgingival sulcus of the maxillary first molar before and/or during pregnancy. They were sacrificed on gestational day\_(GD) 20. Fetuses were evaluated for weight and length. All placentas were fixed in 10% buffered formalin, processed for paraffin embedding, and stained with hematoxylin and eosin. The histopathological analysis of placentas on GD 20 showed that trophoblast cells in labyrinth and junctional zone had a greater density in control group than *Porphyromonas gingivalis*-infected periodontal maternal group. The nucleated-erythrocytes were found more abundant in the fetal blood vessels of *Porphyromonas gingivalis*-infected periodontal maternal group than in the fetal blood vessels of control group. In conclusion, the impaired placental morphology influenced the normal function of placenta to maintain the growth and development of fetus. The decreased placental weight resulted in the decreased of fetal weight and length.

**Key words:** *Porphyromonasgingivalis*, periodontitis, pregnancy, placental development, fetal growth

#### Abstrak

Infeksi *Porphyromonas gingivalis* pada jaringan periodontal maternal dapat mengakibatkan penyebaran *Porphyromonas gingivalis* ke tali pusat janin. *Porphyromonas gingivalis* mungkin mendapatkan akses ke sirkulasi sistemik melalui peradangan jaringan lokal dan mempengaruhi perkembangan plasenta dan janin itu sendiri. Penelitian ini bertujuan untuk menganalisis pengaruh infeksi periodontal oleh *Porphyromonas gingivalis* pada perkembangan plasenta, dan menentukan pengaruhnya terhadap pertumbuhan janin pada model tikus hamil. Tikus betina diinfeksi dengan live-*Porphyromonas gingivalis* konsentrasi  $2 \times 10^9$  sel/ml pada sulkus subgingiva molar pertama maksila sebelum dan/atau selama kehamilan. Tikus betina tersebut dikorbankan pada hari ke-20 kehamilan. Janin dievaluasi untuk berat badan dan panjangnya. Semua plasenta difiksasi dengan 10% bufer formalin, diproses untuk *embedding* parafin, dan diwarnai dengan hematoksilin dan eosin. Analisis histopatologi plasenta pada GD20 menunjukkan bahwa sel-sel trofoblas di zona labirin dan *junctional* memiliki kepadatan yang lebih besar pada kelompok kontrol dibandingkan kelompok periodontal maternal yang diinfeksi

*Porphyromonas gingivalis*. Eritrosit-berinti ditemukan lebih banyak di dalam pembuluh darah janin dari kelompok periodontal maternal yang diinfeksi *Porphyromonas gingivalis* daripada di dalam pembuluh darah janin dari kelompok kontrol. Kesimpulannya, gangguan morfologi plasenta mempengaruhi fungsi normal plasenta untuk mempertahankan pertumbuhan dan perkembangan janin. Penurunan berat plasenta mengakibatkan penurunan berat badan janin dan panjang janin.

**Kata kunci:** *Porphyromonasgingivalis*; periodontitis; kehamilan; perkembangan plasenta; pertumbuhan janin

## Introduction

*Porphyromonas gingivalis* is a Gram-negative, black-pigmented anaerobe associated with several periodontal diseases<sup>1</sup>. This bacteria has most frequently been detected in deep periodontal pockets and has exhibited a low prevalence in healthy periodontal tissue without destructive inflammation<sup>2</sup>. *Porphyromonas gingivalis* has been found to adhere to various oral surfaces in periodontitis patients<sup>3</sup> and has also been detected within gingival tissues *in vivo*<sup>4</sup>. It has also been shown that this organism invades oral epithelial cells *in vitro*<sup>5</sup>. The abilities of *Porphyromonas gingivalis* to adhere and invade have been strongly implicated in the periodontal pathogenicity of this organism. Our previous study showed that *Porphyromonas gingivalis* infection in maternal periodontal tissue can result in *Porphyromonas gingivalis* dissemination to umbilical cord and induction of fetal growth restriction, but *Porphyromonas gingivalis* was not always detected in the umbilical cord from abnormal pregnancies<sup>6</sup>.

The growth and survival of fetus is dependent on placenta, which forms the interface of fetomaternal circulation, facilitates metabolism, gas exchange, and waste disposal of the fetus. In addition, the placenta produces hormones altered maternal physiology during pregnancy, and forms a barrier against the maternal immune system<sup>7</sup>. Murine placenta consists of decidual zone,

junctional zone and labyrinth zone. Labyrinth zone consists of branched villi designed for the efficient exchange of nutrients<sup>8</sup>. Maternal and fetal blood flows are adversely in the labyrinth to maximize the transport of nutrients<sup>9</sup>. If the labyrinth does not obtain the proper pattern, branching and dilatation of vascularization, then perfused placenta will be disrupted so that the diffusion of oxygen and nutrients to be disturbed<sup>10</sup>.

Therefore, we hypothesized that *Porphyromonas gingivalis* and its lipopolysaccharide from periodontal tissue can spread into the uterus through the circulatory system, then induces placental inflammatory response resulting in fetal growth restriction. The aims of this study were to analyze the effect of periodontal infection with *Porphyromonas gingivalis* on placental development, and to determine its effect on fetal growth in a pregnant rat model.

## Materials And Methods

All procedures were approved by the Ethics Committee, Faculty of Medicine, Universitas Gadjah Mada, Yogyakarta, Indonesia. This study had taken adult female *Sprague-Dawley* rats, 2 months old, 150-250 g and primiparous. The rats were maintained on the controlled and standardized conditions. The subjects of study were subdivided into 1) the control group: no *Porphyromonas gingivalis* infection; and 2) the experimental group: an infection of *Porphyromonas*

*gingivalis* before and during pregnancy (Pg-BD). Each group consisted of five pregnant rats.

Induction of experimental periodontitis was performed by injection of 0.05 ml live-*Porphyromonas gingivalis* ATCC 33277 with a concentration of  $2 \times 10^9$  cells/ml into the distopalatal and distobuccal gingival sulcus area of maxillary first molar. Injection was repeated every 3 days for 30 days. For infection after pregnancy, it was also performed by a repeated injection every 3 days for 19 days. Control group rats were injected with saline 0.05 ml as the treatment schedule of the treatment group rats. Then, the female rats were mated with the same strain of male rat overnight ratio 2:1. The next morning, female rats were removed from the cages and examined the vaginal plug. If the vaginal plug was found, the day was recorded as GD1.

The pregnant rats were sacrificed on GD 20. Fetuses were removed post-mortem from the uterus and surrounding membranes. Each fetus was removed from chorioamniotic sac. Placental weight, fetal weight and fetal length were weighed to the nearest microgram. The resorption site and viable fetuses were counted and recorded for each rat. The viability of each fetus was assessed visibly. Fetuses were evaluated for weight and crown-tail length. Blood of umbilical cord was collected from each fetus and pooled per dam.

All placentas were fixed in 10% buffered formalin, dehydrated, processed for paraffin embedding, serial section at 5  $\mu$ m and stained with hematoxylin and eosin. Samples were analyzed using descriptive histology. The density of trophoblast cells in labyrinth zone, junctional zone and decidual zone, and erythrocytes in the fetal blood

vessels were examined by light microscopy. Descriptive histological analysis was carried out by a trained examiner who was blind to the groups.

Numerical variables consisted of placental weight, fetal weight and fetal length. These variables were performed by statistical analyzes to determine effect of *Porphyromonas gingivalis* infection in pregnant rats to fetal growth. Independent samples T-test was performed to compare the placental weight, fetal weight and fetal length of maternal periodontal infection. Linear regression analysis was to analyze the linear correlation between numerical variables. Value of significance was determined as  $P < 0.05$ . Numerical data were presented in mean  $\pm$  standard deviation.

## Results

Placental development and fetal growth was observed on GD 20. This study only observed morphological defects, because abnormalities of the function such as central nervous system disorders could not be detected immediately after the fetus was taken from chorio-amniotic sac. This study showed that there were no fetal morphological defects in all groups, but placental weight, fetal weight and fetal length of the *Porphyromonas gingivalis*-infected periodontal maternal group was lower than the control group (Table 1). Furthermore, placental weight affected ( $P < 0.05$ ) fetal weight and fetal length (Table 2). Each addition of 1 gram of placental weight, it will increase fetal weight at 7.014 grams. In addition, it will also increase fetal length at 58.773 mm.

The histopathological analysis of placentas (Figure 1) showed that trophoblast

cells in labyrinth and junctional zone had a greater density in control group than *Porphyromonas gingivalis*-infected periodontal maternal group. All placentas from *Porphyromonas gingivalis*-infected periodontal maternal group had a lot of spaces between the trophoblast cells. The nucleated-erythrocytes were found more abundant in the fetal blood vessels of *Porphyromonas gingivalis*-infected periodontal maternal group than in the fetal blood vessels of control group.

### Discussion

Pregnancy is a natural condition that must be followed to be able to accept and tolerate the fetus as well in order to obtain good results. This study showed that *Porphyromonas gingivalis* exposure had disrupted this balance. During the experiment, pregnant rats infected with *Porphyromonas gingivalis* has decreased motion activity, but no pregnant rats died spontaneously.

During periodontal infection, the amount of periodontal pathogens may increase dramatically, causing transient bacteremia<sup>11</sup>, which resulted in a selective bacterial colonization in other body parts<sup>12</sup>. Our previous studies showed that *Porphyromonas gingivalis* from maternal periodontal tissue can spread through the blood circulation until colonizes in placenta<sup>6</sup>.

Trophoblast cells in labyrinth and junctional zone of the *Porphyromonas gingivalis*-infected periodontal maternal group had less density than control group. It is thought to be due to *Porphyromonas gingivalis* exposure that causes an increase in apoptosis of trophoblast cells in the labyrinth and junctional zone. Furthermore, the

nucleated-erythrocytes were found more abundant in the fetal blood vessels of *Porphyromonas gingivalis*-infected periodontal maternal group than in the fetal blood vessels of control group. On GD 20, erythrocytes in the fetal blood vessels should not be nucleated.

When nucleated erythrocytes were found in the *Porphyromonas gingivalis*-infected periodontal maternal group on GD 20 then it is suspected that the placenta has undergone developmental disorder, yet still trying to produce fetal erythrocytes to provide for oxygen and nutrients. This assumption is supported by some researchers who stated that the increase in blood levels of fetal nucleated erythrocytes were associated with increased concentrations of erythropoietin, which induces erythropoiesis. Tissue hypoxia resulted in increased levels of erythropoietin production in the liver and stimulated release early erythrocytes from the bone marrow to the cardiovascular system<sup>13-14</sup>. Furthermore, an increasing number of nucleated erythrocytes in the blood of newborns may also be associated with IUGR<sup>15</sup>. Another factor that may contribute to an increased number of nucleated erythrocytes in the blood of newborns is an intrauterine infection. Acute chorioamnionitis resulted in increased concentrations of erythropoietin and the number of nucleated erythrocytes in the blood of newborn babies. Erythropoietin concentrations were higher in newborns of pregnancies with placental inflammation in histopathological analysis<sup>16</sup>. Leikin *et al.*, (1997) also observed an increase in nucleated erythrocytes in cases of placental infection was only demonstrated by histopathological findings but was not found in clinical symptoms<sup>17</sup>. Higher levels of

nucleated erythrocytes were found in premature infants from pregnancies complicated by intrauterine infection without acidosis or hypoxemia<sup>18</sup>. So it can be postulated that the increased number of nucleated erythrocytes may be due to the inflammatory response of the fetus in the placenta.

Impaired fetal growth of the *Porphyromonas gingivalis*-infected periodontal maternal group has impaired placental morphology which is characterized by decreased density of trophoblast cells. Impaired placental morphology greatly affects the normal function of the placenta to maintain the growth and development of the fetus. Placental functions include adequate trophoblast invasion, increased uteroplacental blood flow during pregnancy, transport of nutrients such as glucose and amino acids from mother to fetus, as well as the production and transfer of regulating growth hormones<sup>19</sup>.

The establishment of functional fetal and placental circulation is the earliest events during the development of the embryo or placenta. Increased transplacental exchange that supports the exponential increase in fetal growth during the last half of pregnancy, especially depending on the dramatic growth of placental blood vessels and the resultant increase in umbilical and uterine blood flow<sup>20</sup>. Placental vascular development and function will have an impact on fetal growth and development.

This study showed that placental weight was closely correlated with fetal weight and

fetal length. Decreased placental weight will result in decreased fetal weight and fetal length. Strong correlation between placental weight to fetal weight and fetal length may be influenced by differences in morphological structure of placenta, characterized by the density of trophoblast cells in labyrinth zone. This will probably lead to an increase in the volume fraction of labyrinth zone, and a decrease in the volume fraction of junctional zone. In addition, this study also have found decreased fetal blood vessels and space interhaemal labyrinth of placenta from the *Porphyromonas gingivalis*-infected periodontal maternal group, that will lead to lower diffusion ability of placenta. It can reduce oxygen levels, nutrient absorption, and fetal placental blood flow.

### Conclusion

The impaired placental morphology influenced the normal function of placenta to maintain the growth and development of fetus. The decreased placental weight resulted in the decreased fetal weight and fetal length.

### Acknowledgements

We would like to thank Prof. Marsetyawan HNE. Soesatyo and Prof. Djaswadi Dasuki, each of whom has made invaluable contributions to our work. Their insights and discussions are greatly appreciated.

**Table 1. Maternal periodontal infection correlated with placental weight, fetal weight and fetal length on GD 20**

Variable	Maternal periodontal infection		P
	Control	Pg-BD	
Placental weight, g, n(x±SD)	30(0,62±0,09)	43(0,22±0,03)	0
Fetal weight, g, n(x±SD)	30(4,08±0,43)	43(0,56±0,17)	0
Fetal length, mm, n(x±SD)	30(48,97±1,75)	43(18,39±1,61)	0

Pg-BD : *Porphyromonas gingivalis*-infected periodontal maternal group

**Table 2. Effect of placental weight to fetal weight and fetal length on GD 20**

Variable	Placental weight (gram)			
	N	R <sup>2</sup>	B	P
Fetal weight, gram	141	0,656	7,014	0,000
Fetal length, mm	141	0,609	58,773	0,000





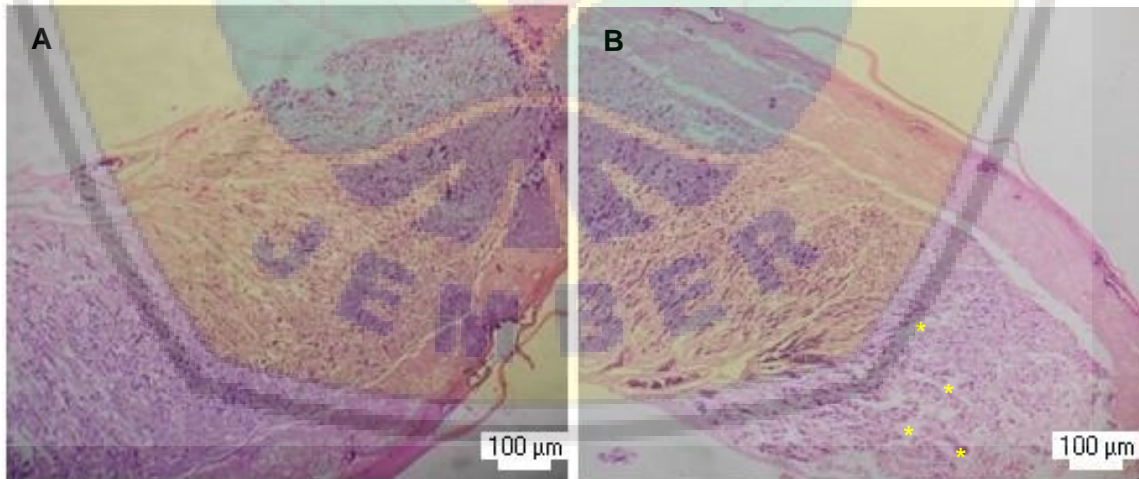

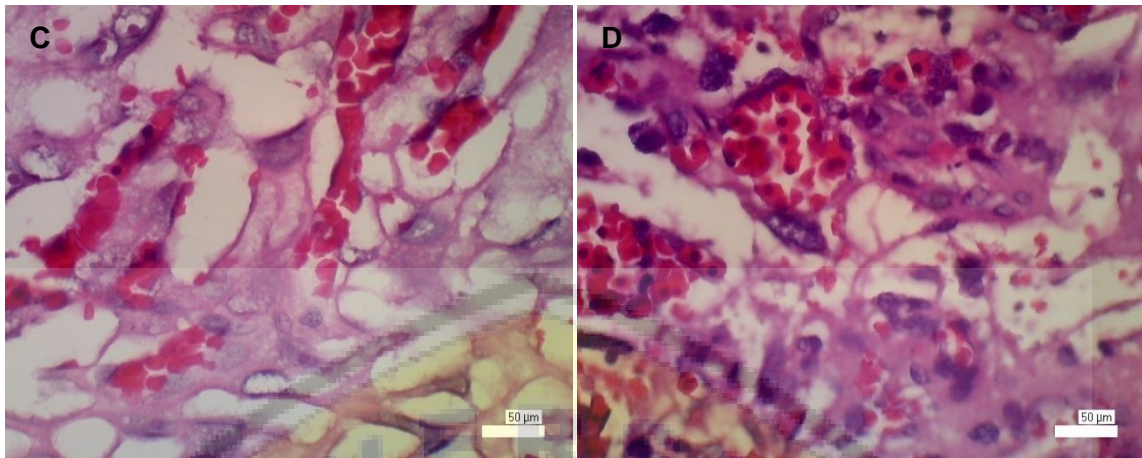

**Figure 1.** The placenta of control group (A) and *Porphyromonas gingivalis*-infected periodontal maternal group (B) on GD 20. The placenta of the control group (A) had a greater density of fetal blood vessels and trophoblast cells in the labyrinth zone and junctional zone than *Porphyromonas gingivalis*-infected periodontal maternal group. Placentas from *Porphyromonas gingivalis*-infected periodontal maternal

group had a lot of spaces between the trophoblast cells (\*), resulting in trophoblast cells became less density (B). 40x Magnification. Labyrinth zone of *Porphyromonas gingivalis*-infected periodontal maternal group (D) had more nucleated erythrocytes in the fetal blood vessels than the control group (C). 400x Magnification.

## References

1. Darveau, RP., Tanner, A., Page, RC. 2000 1997. The microbial challenge in periodontitis. *Periodontol*, 14: 12-32.
2. Griffen, Al., Becker, MR., Lyons, SR., Moechberger, ML., Leys EJ. 1998. Prevalence of *Porphyromonas gingivalis* and periodontal health status. *J Clin Microbiol* 36: 3239-42.
3. Christersson, LA., Fransson, CL., Dunford, RG., Zambon, JJ., 1992. Subgingival distribution of pathogenic microorganism in adult periodontitis. *J Periodontol*, 63:418-25.
4. Papapanou PN., Sandros ,J., Lindberg K, Duncun, MJ., Niederman, R., Nannmark, U., 1994. *Porphyromonas gingivalis* may multiply and advance within stratified human junctional epithelium *in vitro*. *J Periodontal Res*, 29: 374-5.
5. Lamont, RJ., Chan, A., Belton, CM., Izutsu, KT., Vasel, D., Weinberg, A., 1995. *Porphyromonas gingivalis* invasion of gingival epithelial cells. *Infect Immun*, 63: 3878-85.
6. Kusumawardani,B., Soesatyo, M., Dasuki, D., Asmara, W., 2011. Fetal growth restriction in *Porphyromonas gingivalis*-infected pregnant rats. *Dentika Dent J*, 16: 26-30.
7. Cross, JC., 2003. Simmons, DG., Watson, ED., 2003. Chorionallantoic morphogenesis and formation of the placental villous tree. *Ann NY Acad Sc*, 995:84-93.

8. Rossant, J., Cross, JC., 2001. Placental development: lessons from mouse mutants. *Nat Rev Genet*, 2: 538-48.
9. Adamson, SL., Lu, Y., Whiteley, KJ., Holmyard D, Hemberger M, Pfarrer C, Cross, JC., 2002. Interaction between trophoblast cells and the maternal and fetal circulation in the mouse placenta. *Dev Biol*, 250:358-73.
10. Pardi, G., Manconi, AM., Cetin, I., 2002. Placental-fetal interrelationship in IUGR fetuses-a review. *Placenta*, 23(Suppl A): S136-S141.
11. Daly, CG., Mitchell, DH., Highfield, JE., Grossberg, DE., Stewart, D., Bacteremia due to periodontal probing: a clinical and microbiological investigation. *J Periodontol*, 72: 210-4.
12. Haraszthy, VI., Zambon, JJ., Trevisan, M., Zeid, M., Genco, RJ., 2002. Identification of periodontal pathogens in atheromatous plaques. *J Periodontol*, 71:1554-60.
13. Dame, Ch., Juul, SE., 2000. The switch from fetal to adult erythropoiesis. *Clin Perinatol*, 27:507-24.
14. Mandel, D., Littner, Y., Mimouni, FB., Dollberg, S., 2003. Nucleated red blood cells in polycythemic infants. *Am J Obstet Gynecol*, 188:193-5.
15. Baschat, AA., Gembrouch, U., Reiss, I., Gortner, L., Harman, CR., Weiner, CP., 1999. Neonatal nucleated red blood cell counts in growth-restricted fetuses: relationship in arterial and venous Doppler studies. *Am J Obstet Gynecol*, 181:190-5.
16. Maier, RF., Gunther, A., Vogel, M., Dudenhausen, JW., Obladen, M., 1994. Umbilical venous erythropoietin and umbilical arterial pH in relation to morphologic placental abnormalities. *Obstet Gynecol*, 84:81-7.
17. Leikin, E., Garry, D., Visintainer, P., Verma, U., 1997. Correlation of nucleated red blood cell counts in preterm infants with histologic chorioamnionitis. *Am J Obstet Gynecol*, 177: 27-33.
18. Korst, LM., Phelan, JP., Ahn, MO., Martin, GI., 1996. Nucleated red blood cells: an update on the marker for fetal asphyxia. *Am J Obstet Gynecol*, 175: 843-6.
19. Murphy, VE., Smith, R., Giles, WB., Clifton, VL., 2006. Endocrine regulation of human fetal growth: the role of the mother, placenta, and fetus. *Endocrine Rev*, 27: 141-69.
20. Reynolds, LP., Redmer, DA., 1995. Utero-placental vascular development and placental function. *J Anim Sci*, 73: 1839-51.