# Digital Repository Universitas Jember

#### **PUBLIKASI JURNAL**

Spinal cord injury in tuberculous spinal epidural abscess patient with defiiency of vitamin D: a case report with literature review

dr. Azham Purwandhono, M.Si, Sp.N

#### NIP. 1981<mark>051820060410</mark>02

Tenaga pengajar Patologi Anatomi
 Fakultas Kedokteran Universitas Jember

KEMENTERIAN PENDIDIKAN, KEBUDAYAAN, RISET dan TEKNOLOGI UNIVERSITAS JEMBER



Karya Ilmiah di publikasikan pada:

Bali Medical Journal (Bali MedJ) Vol. 11 No. 3 (2022) ISSN 2089-1180 ISSN 2302-2914 (Online).



Q



n f y G+ in | Register | Login

Home > Editorial Board & Reviewer

#### Editor-in-Chief

#### Prof. Dr. Sri Maliawan, SpBS

(Scopus ID), (Google scholar)

srimaliawan@unud.ac.id / maliawans@yahoo.com

Department of Neuro Surgery, Udayana University

Sanglah General Hospital

Bali - Indonesia



#### WEB OF SCIENCE"

# **ELSEVIER**







## Full Indexing List

In Press

Submit An Article

Scopus Citedness

#### **Associate Editor**

#### Prof. Putra Manuaba, M.Phil

(Scopus ID), (Google Scholar)

putramanuaba@unud.ac.id / putramanuaba28@yahoo.com Biomedicine Postgraduate Program, Udayana University

Bali - Indonesia

#### Prof. Ketut Suwiyoga, SpOG

(Scopus ID)

suwiyoga@unud.ac.id

Faculty of Medicine, Udayana University, Sanglah Hospital Denpasar, Bali-Indonesia

#### Editorial Board for Regional America

#### Ankit Sakhuja, M.B.B.S., F.A.C.P., F.A.S.N.

(Scopus ID)

asakhuja@med.umich.edu

Nephrology and Hypertension Cleveland Clinic (United States)

#### Editorial Board for Regional Australia

#### Professor John Svigos, AM

MBBS; DRCOG; CBioEth; FRCOG; FRANZCOG

(Scopus ID)

john@svigos.com.au

Discipline of Obstetrics & Gynaecology

Faculty of Health & Medical Sciences

University of Adelaide, South Australia

#### dr Deasy Ayuningtyas Tandio MPH-MBA.

(OrcidID)

deasytandio@yahoo.com

James Cook University Australia Master of Public Health Master Of Business Administration, Indonesia

#### Editorial Board for Regional Europa

#### Prof. Harald Hoekstra

(Scopus ID)

jsvigos@iprimus.com.au

Universitair Medisch Centrum Groningen, Division of Surgical Oncology, Groningen the Netherland



# Digital Repository Universitas Jember

#### **Prof Huang Qin**

(Scopus ID)

qhuang@cqu.edu.cn

Chairman Dept. of Neurosurgery, Guangdong 999 Hospital Guangzhou China

#### Assoc. Prof. Mohammad Amin Bahrami

(Scopus ID)

aminbahrami1359@gmail.com

Head of healthcare management department, Shahid Sadoughi University of Medical Sciences, Yazd,Iran

#### Dr. Tanveer Beg, PhD

(Scopus ID)

tbmirza@jazanu.edu.sa

Assistant Professor, Department of Biology, Faculty of Science, Jazan University, Jazan, Saudi Arabia.

#### **Editorial Board Members**

#### Prof. Andi Asadul Islam

(Scopus ID), (Google Scholar)

undee@med.unhas.ac.id

Faculty of Medicine Hasanudin University, Makasar-Indonesia

#### Prof. Dr. dr. Abdul Hafid Bajamal, Sp.BS

(Scopus ID)

hfbajamal@gmail.com

Faculty of Medicine Airlangga University, Surabaya-Indonesia

#### Dr. dr. I Wayan Su<mark>darsa, Sp.B(K) Onk, FINACS, FI</mark>CS.

(Scopus ID), (Google Scholar), (Researchgate)

#### dr. I.B. Amertha P. Manuaba, SKed, MBiomed.

(Scopus ID), (Google Scholar), (ORCID), (Researcher ID) (Researchgate)

AmerthaManuaba@gmail.com / Amertha\_Manuaba@unud.ac.id

Faculty of Medicine, Universitas Udayana, Indonesia

#### Editorial inquiries to be addressed to:

email 1: editorbalimedicaljournal@gmail.com

email 2: editor@balimedicaljournal.org

Published by:



For Indonesian Physician Forum and Indonesia College of Surgeons, Indonesia

Pali Medical Journal, Bali-Indonesia



**62** (0369) 225206

Contact

Journal Information

▶ Editorial Board

Abstracting & Indexing

Privacy Statement

• Home

Last Issue

Archive

Author Guidelines

▶ Open-Access Licence

Copyright © 2008-2022 DiscoverSys Inc. All rights reserved.









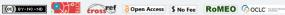









Q

Home > Peer Reviewers

#### Reviewers

#### Prof. Dr. dr. Raka Sudewi, SpS (K)

(Scopus ID)

raka\_sudewi@unud.ac.id/raka\_sudewi2006@yahoo.com Universitas Udayana, Department of Neurology, Bali, Indonesia Scopus Author ID: 12140226200 (H-indexs: 6)

Prof. Dr. dr. Tjok Gd. Bgs. Mahadewa, S.Ked, Sp.BS(K)-Spine

tjokmahadewa@hotmail.com

Universitas Udayana, Department of Neurosurgery, Bali, Indonesia

dr. Dewa Putu Wisnu Wardhana, MD, FICS

(Researchgate ID, (Researcher ID)

wisnu\_wardhana@unud.ac.id

Universitas Udayana, Department of Neurosurgery, Bali, Indonesia

#### Prof. Soo Khee Chee

(Scopus ID)

kheechee.soo@duke-nus.edu.sg

SGH (Singapore General Hospital), National University Hospital, Duke Medical Center Singapore

#### Dr. G Sai sailesh Kumar, Ph.D

(Scopus ID)

saisailesh.kumar@gmail.com

Department of Physiology, Little Flower Institute of Medical Sciences and Research, Angamaly, Kerala, India

#### Dr. Junichi Mizuno

[SCOPUS ID]

Southern Tohoku General Hospital, Department of Neurosurgery, Iwanuma, Miyagi, Japan

#### Prof. Shukla,

[SCOPUS ID]

Banaras Hindu University Institute of Medical Sciences, Varanasi, India

#### Prof. Dr Edward R. T. Tiekink,

[SCOPUS ID], [Google Scholar], [Researchgate]

Sunway University, Malaysia

#### Prof. Dr. David J Young,

**ISCOPUS ID1** 

National University Brunai Darussalam, Brunai

#### Prof. Dr. dr. Made Wardhana, SpKK(K), FINSDV, FAADV

made\_wardhana@yahoo.com

Universitas Udayana, Department of Dermatology and Venerology, Bali, Indonesia

Prof. Dr. dr. Starry H. Rampengan, Sp.JP(K), MARS

starry8888@yahoo.com

(ScopusID), (Google Scholar)











In Press

Submit An Article

Scopus Citedness



#### of Cardiology and Vascular Medicine, Faculty of Medicine, Manado Indonesia Jember Universitas Sam Ratulangi, Departn

#### Dr. dr. A A Mas Putrawati Triningrat, Sp. M (K)

(Google Scolar)

masputra06@gmail.com

Universitas Udayana, Department of Opthalmology, Bali, Indonesia

#### Dr.dr.Tjokorda Gde Agung Senapathi, SpAn.KAR

(Scopus ID), (Researchgate)

tjoksenapathi@unud.ac.id

Universitas Udayana, Department Anesthesia & Reanimation, Bali, Indonesia

Scopus Author ID: 36519653900 (H-indexs: 2)

#### Rani Paramitha Iswari Maliawan, MD, FIHA, M.Biomed, Cardiologist

(Orcid ID), (Researcher ID)

ranimaliawan@yahoo.com / ranimaliawan30@gmail.com

Cardiologist, Staff of Department of Cardiology and Vascular Medicine,

Sanglah General Hospital, Bali, Indonesia

#### dr Deasy Ayuningtyas Tandio MPH-MBA

(orcid ID)

James Cook University Australia Master of Public Health Master Of Business Administration, Indo

#### dr. I Gede Putu Supadmanaba, SKed.

(Scopus ID), (Google Scholar), (Orcid ID)

Biochemistry Department Faculty of Medicine Udayana University, Oncology Master Program Vrije Universiteit Medical Center Amsterdam

#### dr. Made Edwin Sridana, SKed.

(Google Scholar), (Orcid ID), (Researcher), (Researchgate)

Udayana University, Indonesia

#### dr. Dwijo Anargha Sindhughosa, SKed.

(Scopus ID), (Google Scholar), (Orcid ID), (Researcher), (Researchgate)

Udayana University, Bali

#### dr. Patrick Reteng, SKed.

(Googler Scholar), (Orcid ID)

Pembina Medical Scientific Community. Sam Ratulangi University Manado, Indonesia.

#### dr. I Putu Yuda Prabawa, S.Ked., M. Biomed

(Scopus ID), (Google Scholar), (Orcid ID), (Researcher ID), (Researchgate)

Lecturer of Clinical Pathology Department, Faculty of Medicine Udayana University, Indonesia.

#### dr. Randy Sarayar, SKed.

(Orcid ID)

Faculty of Medicine Universitas Indonesia.

#### dr. Agha Bhargah, SKed.

(Scopus ID), (Google Shoolar), (Orcid ID), (Researchgate), (Researcher)

Faculty of Medicine Udayana University, Indonesia.

#### dr. Gede Wirata, S.Ked, M.Biomed

(Scopus ID), (Googler Scholar), (Orcid ID), (Researchgate)

Lecturer Anatomy Departement Faculty of Medicine Udayana University, Indonesia

#### dr. Putu Andrie Setiawan, S.Ked.

(Google Acholar)

Lecturer Departement of Pediatrics, Faculty of Medicine Udayana University, Indonesia

#### Published by:



**1** 62 (0369) 225206

**4** 62 (0369) 225206

For Indonesian Physician

Forum and Indonesia College of Surgeons, Indonesia

■ administrator@balimedicaljournal.org

Pali Medical Journal, Bali-Indonesia

Contact

Journal Information

Editorial Board

Abstracting & Indexing

Privacy Statement

Home

Last Issue

Archive

Author Guidelines

Open-Access Licence









ER







Advanced Search

Q

n f y G+ in | Register | Login

Home > Archives > Vol. 11 No. 3 (2022): (In Press 1 December 2022)

### Vol. 11 No. 3 (2022): (In Press 1 December 2022)

#### ORIGINAL ARTICLE

Pregnancy outcomes in pregnant women with diabetes treated with insulin alone and insulin with metformin

Usama Ahmed Elsaeed, Red<mark>a Ismail Riad, Ahmed Taher,</mark> Mahmoud Elnokeety, Sherif Elanwary

Online First: Sep 22, 2022 |

Abstract

#### ORIGINAL ARTICLE

Symptoms identification of ICD-11 based on clinical NLP mobile apps for diagnosing the disease (ICD-11)

Rizqi Putri Nourma Budiarti, Sritrusta Sukaridhoto, Ilham Achmad Al-Hafidz, Naufal Adi Satrio

Online First: Sep 13, 2022

Abstract

pdf

#### Clarivate **Analytics**

WEB OF SCIENCE

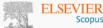





#### ORIGINAL ARTICLE

Restarting living donor kidney transplant during COVID-19: a single center experience

Mochammad Fairuz Zahran, Tanaya Ghinorawa

Online First: Oct 7, 2022 |

Abstract

☑ pdf

#### ORIGINAL ARTICLE

Factors influencing Bromage score in post-spinal anesthesia patients

Resiana Karnina, Nandya Satyaning Rahayu, Muhammad Faruk

Online First: Sep 12, 2022 |

pdf

#### Full Indexing List

In Press

Submit An Article

**Scopus Citedness** 



#### ORIGINAL ARTICLE

Stress due to online learning during the COVID-19 pandemic affects the menstrual cycle in college students

Raden Khairiyatul Afiyah, Nurul Kamariyah, Lono Wijayanti, Siti Nur Hasina, Nisa Wahyu Dika Mila Sari, Ratna Yunita Sari, Rusdianingseh, Firman Suryadi Rahman

Online First: Sep 13, 2022 |

Abstract

🛭 pdf

#### ORIGINAL ARTICLE

Antioxidant activity of Tinospora crispa extracted with different ethanol solvents

Renny Novi Puspitasari , Sri Agus Sudjarwo, Agung Pranoto ,

Online First: Sep 9, 2022 |

Abstract

🗷 pdf

#### ORIGINAL ARTICLE

Effect of secretome of adipose stem cell (ASC) in photoaging skin

Winawati Eka Putri, Anang Endaryanto, Damayanti Tinduh,

#### ORIGINAL ARTICLE

Fibrin glue: an anti-fibrotic agent for contracted

Ivon Bremmy Wydha Saputro, Yulia Primitasari, Susy

Fedik Rantam, Hari Basuki Notobroto, Cita Rosita Sigit Prakoeswa  Online First: Sep 15, 2022    Abstract  Padf	Fatmariyanti, Dyah Fauziah, Budi Utomo Orv Universitas Jember Online First: Nov 9, 2022    Abstract   Ppdf		
ORIGINAL ARTICLE	ORIGINAL ARTICLE		
Transcortical selective amygdalohippocampectomy for intractable mesial temporal lobe epilepsy: a review of outcomes in a single center	Factors to accelerate the reducing stunting cases in Jombang regency, with optimal convergence actions and cross sectoral effort		
Aris Catur Bintoro, Muhamad Thohar Arifin, Harsono, Amin Husni, Surya Pratama Brilliantika, Yuriz Bakhtiar, Novita Ikbar Khairunnisa, Rofat Askoro, Jacob Bunyamin, Soeharyo Hadisapurto, Zainal Muttaqin	Rizki Amalia, Dini Setiarsih , Fildzah Karunia Putri , Paramita Viantry  Online First: Sep 28, 2022		
Online First: Nov 1, 2022			
Abstract	Abstract		
ORIGINAL ARTICLE	ORIGINAL ARTICLE		
Exercise decrease the expression of MCP-1 in perivascular adipose tissue (PVAT) in obese mice	The impact of COVID-19 on personal hygiene behavior of female students in islamic boarding		
Hotimah Masdan <mark>Salim, Aisyah Aisyah, Michio</mark> Shimabukuro	school  Agustina Widayati, Umi Narsih, Homsiatur Rohmatin		
Online First: Sep 11, 2022	Online First: Sep 30, 2022		
Abstract	Abstract		
ORIGINAL ARTICLE	ORIGINAL ARTICLE		
Clinicopathological characteristics and possible risk factors for extrauterine metastases in endometrial carcinoma	Physical fitness assessment for lower limb disability: rationale and design to develop a new formula		
Teuku Mirza Iskandar, Very G <mark>reat Eka Putra, Ediwibowo</mark> Ambari, Endy Cahyono, Lubena	Endang Ernandini, Trevino Aristarkus Pakasi, Dewi Irawati Soeria Santoso, Damayanti Tinduh, Listya Tresnanti Mirtha, Sally Aman Nasution, Anita, Nury Nusdwinuringtyas		
Online First: Oct 13, 2022	Online First: Sep 23, 2022		
Abstract	Abstract		
ORIGINAL ARTICLE	ORIGINAL ARTICLE		
Brachial artery and cephalic vein diameter as maturation predictors of brachiocephalic arteriovenous fistula in end-stage renal diseases with type 2 diabetes mellitus	Association between serum TNF-α level with the incidence of metastases in women with breast cancer in Dr. Soetomo General Hospital, Indonesia		
Dedy Pratama, Ahmad Daenuri, Aria Kekalih, Patrianef Darwis, Muhammad Farel Ferian, Bany Faris Amin	Online First: Nov 13, 2022		
Online First: Oct 4, 2022			
■ Abstract			

#### Digital Repository Universitas Jember ORIGINAL ARTICLE ORIGINAL ARTICLE Association between the levels of muscle-specific Comparative study of SOFA, WSESSSS, and CPIRO creatinine kinase (CK-MM) and the incidence of scoring systems as mortality predictors in a patient persistent myalgia in COVID-19 survivors with complicated intra-abdominal infection Aria Adhiatma, Christrijogo Sumartono Waloejo, Bambang Gigih Laksamana Nugraha, Denny Septarendra, Tomy Pujo Semedi, Hamzah, Prihatma Kriswidyatomo, Pudji Lesmana Online First: Oct 12, 2022 | Online First: Nov 13, 2022 | pdf Abstract 🛭 pdf ORIGINAL ARTICLE REVIEW The effectiveness of topical hyaluronic acid on Acute Sarcopenia in Elderly with COVID-19: An decreasing Interleukin-6 and acceleration of wound Overlooked Problem healing (Push Score) in Wagner II-III diabetic foot I Gusti Putu Suka Aryana, Dian Daniella, Raden Ayu Tuty ulcer in Dr. Soetomo Hospital Surabaya Kuswardhani, Siti Setiati Christian Ibezaro Harazaki Gulo, Puruhito, Hermina Novida Online First: Sep 23, 2022 | Online First: Sep 5, 2022 A pdf Abstract 2 pdf

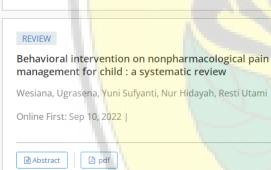

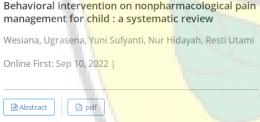

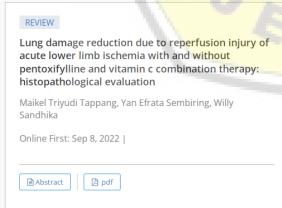

# REVIEW

Clostridium difficile virulence factors as the cause of antibiotic-associated diarrhea (AAD): a literature

Ni Luh Putu Harta Wedari, Ni Nyoman Sri Budayanti, Agus

REVIEW Comparison between mini-Percutaneous

Nephrolithotomy (PCNL) and standard PCNL in pediatric patients: a systematic review and meta-

Kindy Aulia, Widi Atmoko, Ponco Birowo, Nur Rasyid

Online First: Sep 30, 2022 |

_					
	Αŀ	05	tra	act	

pdf

#### REVIEW

Honey as Miracle Therapy for Covid-19: Literature

Amalia Tri Utami, Rizqi Putri Nourma Budiarti

Online First: Sep 15, 2022 |

Abstract

🗷 pdf

#### REVIEW

Comparison of sperm parameters and fertility rate in subclinical varicocele patients treated with varicocelectomy versus no varicocelectomy: a systematic review

# CASE REPORT Digital Repository Universitas Jember

Bali Medical Journal (*Bali MedJ*) 2022, Volume 11, Number 3: 1478-1482 P-ISSN.2089-1180, E-ISSN: 2302-2914



# Spinal cord injury in tuberculous spinal epidural abscess patient with deficiency of vitamin D: a case report with literature review



I Nyoman Semita<sup>1\*</sup>, Ni Njoman Juliasih<sup>2</sup>, Azham Purwandhono<sup>3</sup>, Astuti Setyawardani<sup>4</sup>, Muhammad Yuda Nugraha<sup>4</sup>

<sup>1</sup>Staff of Orthopedic and Traumatology Department, Medical Faculty of Universitas Jember, Soebandi Regional Hospital, Jember, Indonesia; <sup>2</sup>Department of Public Health; School of Medicine; Universitas Ciputra; <sup>3</sup>Staff of Neurology Department, Medical Faculty of Universitas Jember / Soebandi Regional Hospital, Jember, Indonesia; <sup>4</sup>Medical Student of Faculty of Medicine, Universitas Jember/ Soebandi Regional

\*Corresponding author:
I Nyoman Semita;
Staff of Orthopedic and Traumatology
Department, Medical Faculty of
Universitas Jember/ Soebandi Regional
Hospital, Jember, Indonesia;
nyomansemita@yahoo.com

Hospital, Jember, Indonesia;

Received: 2022-05-07 Accepted: 2022-09-12 Published: 2022-11-01

#### ABSTRACT

**Background:** Spinal cord injury is not only caused by trauma but also by non-trauma, such as spinal epidural abscess (SEA). Tuberculous SEA is a rare infectious disorder, a delayed diagnosis associated with morbidity and mortality. The problems of tuberculous SEA is not only infection but also neurological deficit, axial back pain, pathological fracture, deformity, and socioeconomic and psychogenic problem. There are a few cases of SEA caused by *Mycobacterium tuberculosis*, mostly caused by *Staphylococcus aureus* with decreasing body's defense mechanism caused by a deficiency of vitamin D. This study aimed to evaluate the neurological recovery of non-traumatic spinal cord injury caused by spinal tuberculosis with spinal epidural abscess and vitamin D deficiency that treated with vitamin D as an adjuvant.

Case Report: A 31-year-old female came to the orthopedic clinic with paraparesis ASIA grade C, axial back pain, and spinal deformity for three months, with vitamin D levels of 15.5 ng/ml. MRI showed epidural abscess at the level of the 10th-11th thoracic vertebrae, spondylodiscitis of the 10th-11th thoracic vertebrae accompanied by paraspinal abscess of the 8th thoracic vertebrae to the 1st lumbar vertebra. The diagnosis was confirmed by cultured and histopathological examination. The treatment was surgery, followed by anti-TB drugs and daily vitamin D 5000 IU for one year. After one year of follow-up, the patient returned to work without a neurological deficit and axial back pain.

**Conclusion:** This report describes the importance of early diagnosis and proper treatment of spinal cord injury in tuberculous SEA with a deficiency of vitamin D.

**Keywords:** Case Report, Deficiency of vitamin D, Mycobacterium tuberculosis, Spinal Epidural Abscess. **Cite This Article:** Semita, I.N., Juliasih, N.N., Purwandhono, A., Setyawardani, A., Nugraha, M.Y. 2022. Spinal cord injury in tuberculous spinal epidural abscess patient with deficiency of vitamin D: a case report with literature review. *Bali Medical Journal* 11(3): 1478-1482. DOI: 10.15562/bmi.v11i3.3008

#### **INTRODUCTION**

Tuberculous Spinal Epidural Abscess (SEA) is a rare infectious disorder with an incidence of 1-2/10000 of spinal epidural space caused by Mycobacterium tuberculosis. The problems are delayed diagnosis and treatment, infection, spinal cord injury, axial back pain, pathological fracture, deformity, and socioeconomic and psychogenic problems.1-3 *Staphylococcus aureus* is the most common pathogen, whereas mycobacterium tuberculosis is a few pathogens of SEA.4 Most TB patient has lower nutritional status. Vitamin D is an important nutrient for maintaining bone health and a potential immunomodulator of the innate immune response that acts as a cofactor for the induction of antimicrobial activity.

It is very important for the body's defense system against tuberculosis infection, especially in the action of macrophages. Vitamin D has been found to play an important role in spinal TB healing through mechanisms inducing autophagy and increases spinal cord regeneration by angiogenesis, apoptosis and neurogenesis.5 Vitamin D deficiency can increase the risk of tuberculous infection and the risk of developing tuberculous SEA.<sup>5</sup> Here we report a case of spinal cord injury in tuberculous SEA caused by Mycobacterium tuberculosis with a deficiency of vitamin D, a 31-year-old female patient. The diagnosis was done by Magnetic Resonance Imaging (MRI), histopathological examination and microbiological investigations on the aspirated pus.1,2,4

#### **CASE PRESENTATION**

A 31-year-old female came to the orthopedic clinic on January 14th, 2020, with a history of axial back pain. She couldn't walk for the past three months. The patient had no history of pulmonary tuberculosis. The patient was non-HIV, non-diabetic and had no history of trauma or surgery. On physical examination, the patient was febrile, with tenderness, kyphosis, and paraplegia inferior ASIA grade C. The pulse was 110/min, B.P. 110/80 mmHg. Laboratory investigations showed Hb 9.8 g/dL, total leukocyte count of 13,700/ml, lymphocyte count 2.740/ml, and vitamin D levels 15.5 ng/ml (normal 30-100 ng/ml).

Plain X-ray of the thoracolumbar spine in lateral and AP views revealed kyphosis,

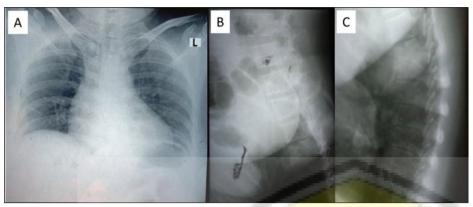

Figure 1. Plain X-ray. A. thoracic anteroposterior. B, C. Thoracolumbal spine in lateral view.

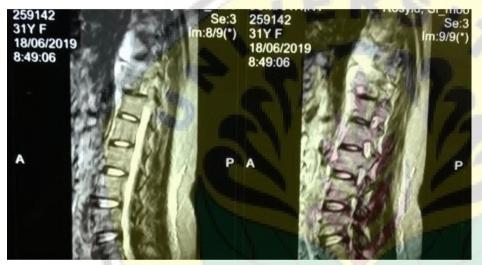

Figure 2. MRI of Thoracolumbal (sagittal view).

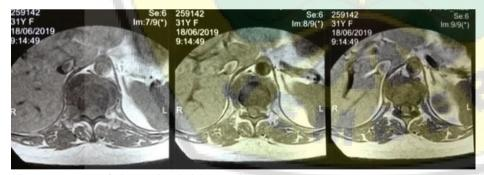

**Figure 3.** MRI of Thoracolumbal (coronal view).

destruction of bone, and compression fracture of spine 10th-11th (Figure 1), while chest x-ray was within normal limits (Figure 1A). MRI of the thoracolumbar spine of sagittal and coronal position showed epidural abscess at the level of the 10th-11th thoracic vertebrae compressing the spinal cord, spondylodiscitis of the 10th-11th thoracic vertebrae accompanied by subligamentous spreading and paraspinal abscess of the 8th thoracic

vertebrae to the 1st lumbar vertebra (Figure 2 and 3).

The patient underwent circumferential decompression and fusion surgery. Surgical findings were compression of the spinal cord by abscess and bone fragments, granulation tissue and pus in the epidural space. The granulation tissue with a volume of 0.5 cc in white and gray irregular shapes was sent to the histopathology laboratory for identification. It was identified as a

granulation tissue consisting of extensive caseous necrosis with several granulosa, histiocyte, epithelioid cells with an oval nucleus, lymphocytes, and multinucleated giant cell Langerhans as chronic granulomatous inflammatory (Figure 4). After three weeks of incubation, microbiological examinations of the pus using acid-fast bacilli in Ziehl-Neelsen staining and culture on Lowenstein Jensen's (LJ) media revealed the buff and tuff colonies of M. tuberculosis (Figure 5).

The patient has not had any treatment before for this disease. The patient's poor socioeconomic status made the patient not come to the physician. Though the late treatment from the onset of disease. The patient was started on Category I: Directly Observed Treatment Short Course (DOTS) therapy, i.e., 2H3R3Z3E3 (H: Isoniazid (600 mg), R: Rifampicin (450 mg), Z: Pyrazinamide (1500 mg), Ethambutol (1200 mg) for two months), followed by 4H3R3 (H: Isoniazid (600 mg), R: Rifampicin (450 mg)), for 10 months. A daily vitamin D intake of 5000 IU was consumed for one year. The patient started therapy on May 23rd, 2020 and responded well to the treatment when the last follow-up was taken one year after treatment (May 23rd, 2021). The patient returned to work, with complete recovery of the power of the lower limbs, without residual neurological deficits, axial pain, and spine deformity (Figure 6).

#### **DISCUSSION**

Vitamin D as a fat-soluble micronutrient is important for calcium and phosphate balance, vascular health, cell differentiation, and proliferation. The traditional role of vitamin D is to keep the balance of calcium and phosphate metabolism in order to support osteoblast control and maintain bone formation. Vitamin D's non-classical functions include inhibiting the proliferation of cancer cells, regulating cell death by preventing cell hyperplasia, and acting as an immune system immunomodulator.<sup>5–7</sup>

When the skin is not exposed to sunlight and is not receiving enough vitamin D from food sources, vitamin D insufficiency develops. Vitamin D insufficiency in this patient is thought to be brought on by inadequate nutrition and

sun exposure. The enzyme 25-hydroxylase in the endoplasmic reticulum of the liver converts sunlight (vitamin D3) and the vitamins D2 and D3 found in diet into serum 25(OH)D. In the proximal tubule of the kidney, 25 (OH) D is hydroxylated

to 1,25 (OH) 2D. Since the active form of vitamin D is spread throughout the body, the amount of vitamin D 25-OH in the blood provides the most precise indication of the body's vitamin D status. Serum vitamin D 25-OH levels between 30 and

100 ng/ml are considered acceptable, while levels between 21 and 29 ng/ml indicate insufficiency and toxicity if they exceed 150 ng/ml.5

Vitamin D is an immunomodulator by lowering levels of inflammatory proteins and increasing antimicrobial, which destroys Mycobacterium tuberculosis. The 1,25(OH)2D form is an active metabolite of vitamin D that can affect the phagocytic ability of macrophages to suppress intracellular tuberculous growth after binding to the vitamin D receptor (RVD) expressed in macrophages. If there is a deficiency of 1,25 (OH) 2D serum levels, the ability to phagocytose macrophages will decrease so that tuberculous infection can develop into tuberculous disease.5-7

There is a ton of research demonstrating the link between Vitamin D deficiency and tuberculosis.5-7 Vitamin supplementation, administered daily and consistently for six months, increases the expression of VDR during transcription and enhances the efficacy of anti-TB medication therapy.6 The mechanisms of vitamin D in controlling autophagy are stated by activation of VDR in the expression of cathelicidin and increasing nitric oxide (NO). Cathelicidin also requires Vitamin D (the Ca2+ mobilizing agent) to reach the antigen of MTB in immature macrophages and

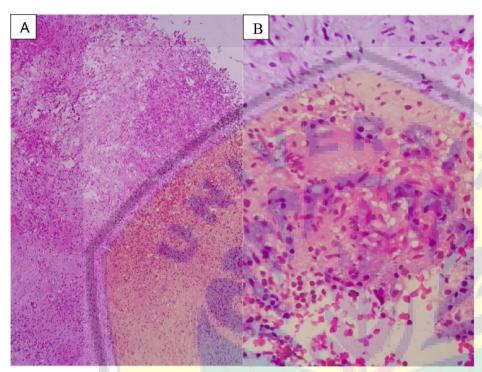

**Figure 4.** Histopathological observations support the diagnosis of *M. tuberculosis* with the presence of granulation tissue, caseous necrosis, and multinucleated Langerhans giant cells. Observation with a light microscope objective magnification 10x, 40x.

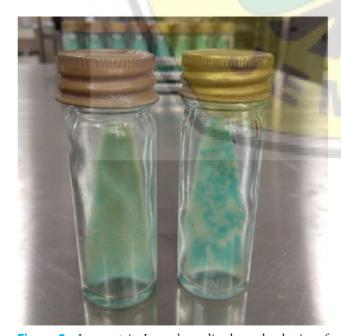

Figure 5. Lowenstein Jensen's media showed colonies of M. Tuberculosis

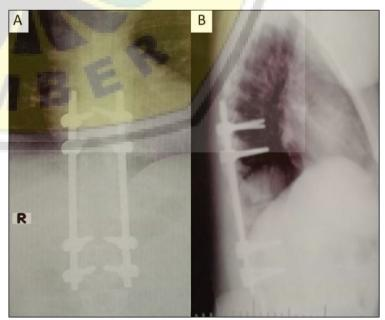

**Figure 6.** Evaluation after one-year treatment.

the help of Ca2+/calmodulin-dependent kinase (CaMKK)- $\beta$ .<sup>6,7</sup> By raising the activity of nitric oxide synthase, which causes alterations in the mitochondrial membrane and releases of cytochrome C, vitamin D heightens apoptosis.<sup>7</sup>

By raising vascular endothelial growth factor (VEGF) expression and release in vascular smooth muscle cells (VSMC) in vitro by direct binding of the VDR, a transcription factor, to the VEGF promoter, the active form of vitamin D also enhances angiogenesis.6 Vitamin D deficiency might affect the expansion of immature neurons, differentiation, and protein expression within neurons, decreased glutamate and glutamine levels and expanded Gamma-Amino Butyric Acid (GABA) levels neurogenesis. This mechanism explains that supplementation of vitamin D might enhance the neurogenesis process.7 In this case, report, after daily vitamin D treatment, the patient gets normal recovery from SEA and spine TB.

Following tuberculous spondylitis, diabetes mellitus, alcoholism, intravenous drug addiction, and HIV/AIDS are the most often occurring probable SEA causes. Age, early diagnosis, and the extent of neurological involvement are the three main prognostic markers in SEA patients.8 Tuberculous spondylitis accounts for less than 1% of all tuberculosis infections, the extreme form of skeletal tuberculous is considered, with potential neurological symptoms due to compression of the neural structures by abscess, bone fragments, fibrosis, and vascular problem.8,9 It can also contribute to spinal deformity, substantial destruction, and instability of the vertebral structure. 10,11

Tuberculous SEA is a rare disease with an incidence of 1-2 per 10,000, 11,12 late complication of tuberculous spondylitis, compressing the spinal cord result in spinal cord injury. 1,2,9 The tuberculous SEA has been reported in developing countries associated with deficiency of vitamin D, diabetes mellitus, and HIV/AIDS. The extradural space has affluent blood flow, most commonly, hematogenous infections occur via hematogenous spread from urinary tract infection, soft tissue infection, respiratory tract infections, or through the direct extension of infected tissue. Any level of the spine, including

the lumbar and cervical spine, may be affected by tuberculous spondylitis, though the multilevel lower thoracic spine region is where it is most frequently found. The disease typically spreads via the hematogenous route or direct extension from the paraspinal to the spine. As in our patient, noncontiguous infection sites as well as three adjacent vertebral bodies may be affected.<sup>13</sup>

Staphylococcus aureus is the most typical cause of SEA. Mycobacterium tuberculosis is just the root cause of 2% of these illnesses. Mycobacterium TB enters the spinal canal through the epidural space and seeds the sterile region between the dura mater and vertebral wall, causing a suppurative infection in this small space. Pyogenic infection and abscess formation happen after bacteria penetrate the epidural space.3,13 The following mechanisms contribute to the spinal cord injury in tuberculous SEA: I direct abscess compression, (ii) thrombosis and thrombophlebitis of surrounding veins, (iii) disruption of arterial blood flow, and (iv) inflammation brought on by bacterial toxins and mediators. 13-15

About 9% of patients with SEA had two or more noncontiguous patches of pyogenic collections, despite the fact that hematogenous spreading is the most common cause of SEA. 15,16 As our patient showed tuberculous spondylodiscitis of the 10th-11th thoracic vertebrae spine accompanied by epidural abscess at the level of the 10th-11th thoracic vertebrae, subligamentous spreading, and paraspinal abscess of the 8th thoracic vertebrae to the 1st lumbar vertebra spine.

Spinal cord injury in tuberculous SEA requires urgent surgical intervention, including circumferential decompression and fusion, followed by anti-TB drugs as the treatment choice. 17-19 Vitamin D deficiency requires daily administration of oral vitamin D to improve the immune system.8 The length and initial severity of the neurologic deficit are correlated with the extent of neurologic recovery following surgery. The mortality rate of this case is around 2%-20%. Failure of early diagnosis and treatment caused by the clinical presentation of the tuberculous SEA is more insidious than tuberculous spondylitis. 17-19

#### CONCLUSION

Spinal cord injury due to compression of the neural structures by tuberculous of SEA is a severe form of the tuberculous spine associated with deficiency of vitamin D. Case report describe the importance of early diagnosis and proper treatment, especially vitamin D administration as an adjuvant of surgery and oral anti TB drugs to get an excellent result.

#### **ACKNOWLEDGMENTS**

None.

#### **ETHICAL STATEMENT**

Informed written consent was obtained from the patient for the publication of this report and any accompanying images.

#### **CONFLICT OF INTEREST**

The authors declare that they have no conflict of interest.

#### **FUNDING**

There is no funding or financial disclosure in this research.

#### **AUTHOR CONTRIBUTIONS**

Conceptualization: INS. Visualization: MYN. Writing - original draft: INS, AW, MYN. Writing - review & editing: NNJ, AP

#### CARE CHECKLIST (2016) STATEMENT

The authors have read the CARE Checklist (2016), and the manuscript was prepared and revised according to the CARE Checklist (2016)

#### **REFERENCES**

- . Tetsuka S, Suzuki T, Ogawa T, Hashimoto R, Kato H. Spinal Epidural Abscess: A Review Highlighting Early Diagnosis and Management. *JMA J.* 2019/10/24. 2020;3(1):29–40. Available from: https://pubmed.ncbi.nlm.nih.gov/33324773
- Vakili M, Crum-Cianflone NF. Spinal Epidural Abscess: A Series of 101 Cases. Am J Med. 2017;130(12):1458–63. Available from: http:// dx.doi.org/10.1016/j.amjmed.2017.07.017
- Bond A, Manian FA. Spinal Epidural Abscess: A Review with Special Emphasis on Earlier Diagnosis. Biomed Res Int. 2016/12/01.

# CASE REPORT Digital Repository Universitas Jember

- 2016;2016:1614328. Available from: https://pubmed.ncbi.nlm.nih.gov/28044125
- Stratton A, Gustafson K, Thomas K, James MT. Incidence and risk factors for failed medical management of spinal epidural abscess: a systematic review and meta-analysis. J Neurosurg Spine. 2017;26(1):81–9. Available from: http:// dx.doi.org/10.3171/2016.6.spine151249
- Garg D, Goyal V. Spinal Tuberculosis Treatment: An Enduring Bone of Contention. *Ann Indian Acad Neurol*. 2020/07/16. 2020;23(4):441–8. Available from: https://pubmed.ncbi.nlm.nih.gov/33223659
- Huang S-J, Wang X-H, Liu Z-D, Cao W-L, Han Y, Ma A-G, et al. Vitamin D deficiency and the risk of tuberculosis: a meta-analysis. *Drug Des Devel Ther*. 2016;11:91–102. Available from: https://pubmed.ncbi.nlm.nih.gov/28096657
- Groves NJ, Burne THJ. The impact of vitamin D deficiency on neurogenesis in the adult brain. Neural Regen Res. 2017;12(3):393-4. Available from: https://pubmed.ncbi.nlm.nih. gov/28469647
- Madhuripan N, Hicks RJ, Feldmann E, Rathlev NK, Salvador D, Artenstein AW. A Protocol-Based Approach to Spinal Epidural Abscess Imaging Improves Performance and Facilitates Early Diagnosis. J Am Coll Radiol. 2018;15(4):648-51. Available from: http://dx.doi.org/10.1016/j.jacr.2017.09.041
- Eltorai AEM, Naqvi SS, Seetharam A, Brea BA, Simon C. Recent Developments in the Treatment of Spinal Epidural Abscesses. Orthop

- Rev (Pavia). 2017;9(2):7010. Available from: https://pubmed.ncbi.nlm.nih.gov/28713526
- Chima-Melton C, Pearl M, Scheiner M. Diagnosis of spinal epidural abscess: a case report and literature review. Spinal cord Ser cases. 2017;3:17013. Available from: https:// pubmed.ncbi.nlm.nih.gov/28435744
- Alerhand S, Wood S, Long B, Koyfman A. The time-sensitive challenge of diagnosing spinal epidural abscess in the emergency department. Intern Emerg Med. 2017;12(8):1179–83.
   Available from: <a href="http://dx.doi.org/10.1007/s11739-017-1718-5">http://dx.doi.org/10.1007/s11739-017-1718-5</a>
- Toppo AJ, Rogerson A, Oh DHW, Tybor DJ, Wurcel AG, Salzler MJ. Injection Drug Use in Patients With Spinal Epidural Abscess. Spine (Phila Pa 1976). 2020;45(12):843–50. Available from: http://dx.doi.org/10.1097/ brs.00000000000003401
- Babic M, Simpfendorfer CS. Infections of the Spine. Infect Dis Clin North Am. 2017;31(2):279– 97. Available from: http://dx.doi.org/10.1016/j. idc.2017.01.003
- Hewson DW, Bedford NM, Hardman JG. Spinal cord injury arising in anaesthesia practice.
   Anaesthesia. 2018;73:43–50. Available from: http://dx.doi.org/10.1111/anae.14139
- Moatz B, Michael K, Rhee JM. Spinal epidural abscesses: Diagnosis and current treatment options. Semin Spine Surg. 2016;28(3):143-9. Available from: http://dx.doi.org/10.1053/j. semss.2015.07.004

- Epstein NE. Timing and prognosis of surgery for spinal epidural abscess: A review. Surg Neurol Int. 2015;6(Suppl 19):S475–86. Available from: https://pubmed.ncbi.nlm.nih.gov/26605109
- Patel AR, Alton TB, Bransford RJ, Lee MJ, Bellabarba CB, Chapman JR. Spinal epidural abscesses: risk factors, medical versus surgical management, a retrospective review of 128 cases. Spine J. 2014;14(2):326–30. Available from: http://dx.doi.org/10.1016/j. spinee.2013.10.046
- Berbari EF, Kanj SS, Kowalski TJ, Darouiche RO, Widmer AF, Schmitt SK, et al. 2015 Infectious Diseases Society of America (IDSA) Clinical Practice Guidelines for the Diagnosis and Treatment of Native Vertebral Osteomyelitis in Adultsa. Clin Infect Dis. 2015;61(6):e26–46.
   Available from: http://dx.doi.org/10.1093/cid/ civ482
- Artenstein AW, Friderici J, Visintainer P. A Predictive Model Facilitates Early Recognition of Spinal Epidural Abscess in Adults. West J Emerg Med. 2018/02/12. 2018;19(2):276–81.
   Available from: https://pubmed.ncbi.nlm.nih. gov/29560054



This work is licensed under a Creative Commons Attribution