E-ISSN: 1309-100X

# Journal of

International

Dental and Medical

## Research

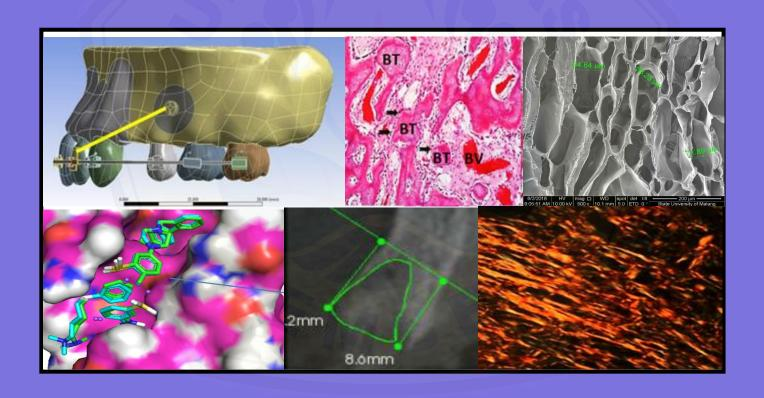

2019 - Vol. 12 - No. 4

http://www.jidmr.com



### ernational Dental and Medical Research / ISSN: 1309-100X

### **TABLE OF CONTENTS / 2019; 12 (4)**

### **DENTISTRY**

**EXPERIMENTAL ARTICLE** 

1. Mechanical Properties of Dental Composite Reinforced with Natural Fiber

Goh Wan Theng, Yanti Johari, Ismail Ab Rahman, Nor Aidaniza Abdul Muttlib, Mohd Nazrulhuzaimi Md Yusuf, Rabihah Alawi

Pages 1242-1247

**EXPERIMENTAL ARTICLE** 

2. Frequency Distribution of Missing Teeth in Down Syndrome Children at POTADS Foundation Nadiya M. Alwafa, Yetty Herdiyati, Eriska R, Risti SP, Willyanti Soewondo, Inne S. Sasmita Pages 1248-1252

**EXPERIMENTAL ARTICLE** 

3. MTA1 Expression in Salivary Mucoepidermoid Carcinoma: with Special Emphasis on Grading **Systems** 

Omar I. Ahmed, Lehadh M. AL-Azzawi Pages 1253-1257

**EXPERIMENTAL ARTICLE** 

4. The Potency of Carboxymethyl Chitosan/Amorphous Calcium Phosphate (CMC/ACP) as a Noncollagen **Protein Analog to Dentine Remineralization** 

Atria Mya Kelani, Nilakesuma Djauharie, Ratna Meidyawati, Endang Suprastiwi, Rivanti Irmadela Devina Pages 1258-1262

**EXPERIMENTAL ARTICLE** 

5. Effect of a Glide Path with Rotary Files on Apical Extrusion of Intra-Canal Debris during Root Canal Preparation Using a Reciproc System: an in vitro Study

Alaa Shaker, Mohamad Salem Rikab, Moahmmad Alharissy Pages 1263-1267

**EXPERIMENTAL ARTICLE** 

6. Effect of Collagen-Activated Platelet-Rich Plasma in The Fibroblast Migration of The Periodontal Ligament

Kosno Suprianto, Kwartarini Murdiastuti Pages 1268-1273

**EXPERIMENTAL ARTICLE** 

7. Comparison of Bond Strength between Selected Orthodontic Adhesives versus Anterior Restorative **Materials** 

Mohd Haikal Muhamad Halil, Iswan Zuraidi Zainol, Khairul Bariah Chi Adam, Wan Nur Farhana Wan Rosman, Siti Zulaikha Ahmad

Pages 1274-1279

**EXPERIMENTAL ARTICLE** 

8. Carbonate Hydroxyapatite-Hyaluronic Acid as Bone Healing Accelerator: in-vitro and in-vivo Studies on the Alveolar Bone of Wistar Rats

Ernie Maduratna Setiawatie, Prihartini Widiyanti, Muhammad Ryan, Muhammad Rubianto Pages 1280-1286

**EXPERIMENTAL ARTICLE** 

9. Effects of Docosahexaenoic Acid (DHA) Microalgae(R) on Orthodontic Tooth Movement in the New **Zealand White Rabbit** 

Dyah Karunia, Pinandi Sripudyani, Sofia Mubarika, Sitarina Widyarini Pages 1287-1292







### **TABLE OF CONTENTS / 2019; 12 (4)**

**EXPERIMENTAL ARTICLE** 

10. Anti-cancer and Anti-proliferation Activity of Ethyl Asetat Extract from Ant Nest (Myrmecodia pendans) in Burkitt's Lymphoma Cancer Cells

Harun Achmad, Sumintarti, Hendrastuti Handayani, Melyanti Sari Pages 1293-1297

**EXPERIMENTAL ARTICLE** 

11. Tooth Coating Gel with Casein Phosphopeptide–Amorphous Calcium Phosphate and Propolis to Prevent Dental Caries

Sri Angky Soekanto, Nadiya Nur Husniah, Lucia Purwanti, Nindya Sulistyani, Heri Hermansyah, Anondho Wijanarko, Muhamad Sahlan Pages 1298-1304

**EXPERIMENTAL ARTICLE** 

12. Absorbance thickness in the formation of biofilm produced by Candida albicans due to glucose, lactose, protein (soy) and iron induction

Indah Listiana Kriswandini, Aqsa Sjuhada Oki, Hendrik Setia Budi Pages 1305-1309

**EXPERIMENTAL ARTICLE** 

**13.** Application of Active Charcoal as An Ingredient of A Natural Bleaching Teeth Mirna Febriani, Ferry Jaya, Harwidadtih Ayuning Tyas, Inne S. Sasmita Pages 1310-1321

**EXPERIMENTAL ARTICLE** 

14. Effect of a Light-Curing Unit on the PGE2 Concentration from the Pulp Fiber in an Animal Model Decky J. Indrani, Ratna S. Dewi, Rachmitasari Noviana, Permanawati Permanawati, Bernard Kurniawan Pages 1322-1327

**EXPERIMENTAL ARTICLE** 

15. Effect of Diabetes during Pregnancy to Fetal Tooth Germ Growth and Development Muhammad Nadhir Alkaff, Mei Syafriadi Pages 1328-1334

**EXPERIMENTAL ARTICLE** 

16. The Effect of Papain Towards mRNA Expression OF gtfB, gtfC, gtfD, gbpB and Streptococcus Mutans Biofilm Mass Formation

Meirina Gartika, Mieke Hemiawati Satari, Alex Chairulfattah, Dany Hilmanto Pages 1335-1342

**EXPERIMENTAL ARTICLE** 

17. Propolis Microgel as Protective Agent for Odontoblast Cell in External Bleaching Nurhayaty Natsir, Juni Jekti Nugroho, Maria Tanumiharja, Sri Ekasari, Fuad Husain Akbar Pages 1343-1347

**EXPERIMENTAL ARTICLE** 

18. Comparison on Shear Bond Strength between Precoated and Non-Precoated Adhesive Technique (an in vitro Study)

Luh De Puspita Dewi, Jusuf Sjamsudin, I Gusti Aju Wahju Ardani Pages 1348-1354

**EXPERIMENTAL ARTICLE** 

19. Fabrication of Chitosan-Chondroitin Sulfate/Hydroxyapatite Composite Scaffold by Freeze Drying Method

Aminatun, Yunita Indriani, Dyah Hikmawati Pages 1355-1362





### **TABLE OF CONTENTS / 2019; 12 (4)**

**EXPERIMENTAL ARTICLE** 

20. Antioxidant Effect of Red Dragon Fruit Peel (Hylocereus polyrhizus) Extract in Chronic Periodontitis Rats

Hendrik Setia Budi, Wisnu Setyari Juliastuti, Ni Putu Clara Pitaloka Pages 1363-1367

**EXPERIMENTAL ARTICLE** 

21. Enhancement of IL23-Independendent IL17 Level on Intraperitoneal Injection of Candida albicans Cell Wall in Wistar Male Rat

Erna Sulistyani, Yoes Prijatna Dachlan, Suhartono Taat Putra Pages 1368-1371

**EXPERIMENTAL ARTICLE** 

22. Physical and Bacteriological Properties Fluoridated Bottled Drinking Water Diyah Fatmasari, Tri Wiyatini, Marichatul Jannah, Marsum Marsum, Karunia F Macdonalds Pages 1372-1375

**EXPERIMENTAL ARTICLE** 

23. The Fabrication and Characterization of Chitosan-Ethanol Extracted Aloe vera Scaffold for Alveolar Bone Healing Application

Sularsih, Soetjipto, Retno Pudji Rahayu Pages 1376-1381

**EXPERIMENTAL ARTICLE** 

24. Vegf Regulates Osteoblast Differentiation in Tension and Pressure Regions Orthodontic Tooth Movement Administered with Hyperbaric Oxygen Therapy

Arya Brahmanta, Noengki Prameswari Pages 1382-1388

**CLINICAL ARTICLE** 

25. The Role of Biomarkers and Intra-Abdominal Pressure in Diagnosing and Predicting Mortality of Intra-Abdominal Infections

Dafina Mahmutaj, Bedri Braha, Shaip Krasniqi, Valbona Zhjeqi, Agon Rrusta Pages 1389-1396

**CLINICAL ARTICLE** 

26. Application of Apatite Carbonate Membrane Effect to Bleeding on Probing after Scaling and Root Planing

Ira Komara, Nunung Rusminah, Ina Hendiani, Siti Sopiatin, Nuryanni Dihin Utami Pages 1397-1401

**CLINICAL ARTICLE** 

27. A Modified Method to Assess the Sagittal Jaw Relationship Yasir R. Al-Labban, Zainab M. Kadhom, Mohammed Nahidh Pages 1402-1408

**CLINICAL ARTICLE** 

28. Nutritional Status of Hospitalized Nonsurgery Patients at a Nationwide Referral Hospital in Indonesia Ina Farhaniah, Adiningsih Srilestari, Kemas Abdurrohim, Abdul Latif Pages 1409-1415

**CLINICAL ARTICLE** 

29. The Prevalence of Peg Shaped and Missing Permanent Maxillary Lateral Incisors In Non-Syndromeic Orthodontic Patients

Jameel Kifayatullah, Saqib Ali, Fazal Shahid, Imran Farooq, Shifat A Nowrin, Mohammed Asif Ali Ansari, Mohammad Khursheed Alam

Pages 1416-1420





### **TABLE OF CONTENTS / 2019; 12 (4)**

**CLINICAL ARTICLE** 

30. The Relationship Between Skeletal and Dental Characteristics in Patients with Class II Malocclusion I Gusti Aju Wahju Ardani, Diamanta Anandamaya, Alida Pages 1421-1425

**CLINICAL ARTICLE** 

31. Efficacy of Acellular Dermal Matrix Versus Free Gingival Graft for Increasing the Width of Attached Gingiva: A Clinical Trial

Nima Naddafpour, Asieh Mozaffari, Baharak Ghaedi, Kimia Najafi, Arash Ghaffari Pages 1426-1432

**CLINICAL ARTICLE** 

**32.** Types of Palatal Rugae for Sex Determination in the Indonesian Subpopulation
Rossy Sylvia Basman, Risco Taufik Achmad, Dian Retno Utari, Tigor Rona Airlangga Harya Bima,

Elza Ibrahim Auerkari

Pages 1433-1435

**CLINICAL ARTICLE** 

33. Evaluation of Topical Application of SIDR Honey in the Management of Radiotherapy Induced Oral Mucositis

Hesham Shokry Ismail, Ahmed Shawkat Hashem, Tamer Elsayed Eysa Elsayed, Mohammad Khursheed Alam

Pages 1436-1446

**CLINICAL ARTICLE** 

34. Determination of Oral Hygiene Status (OHI-S) and Dental Health Status (def-t) of Elementary School Age Children in Bandung City

Emma Rachmawati, Ame Suciati Setiawan, Ayu Trisna Hayati, Risti Primarti Saptarini, Dyah Nindita Carolina, Nunung Rusminah

Pages 1447-1451

**CLINICAL ARTICLE** 

35. Internet Addiction among Dental Students in Malaysia

Ali S Radeef, Ghasak G Faisal Pages 1452-1456

**CLINICAL ARTICLE** 

**36.** Factors Related to Dental Caries in Children (3–5 Years) at Grogol Utara, South Jakarta Iwany Amalliah Badruddin, Febriana Setiawati, Rizqi Assyifa Fauzia, Rezky Fauziah Permatasari,

Preticia Lee

Pages 1457-1462

**CLINICAL ARTICLE** 

37. The Prevalence of Mesioangular Impacted Lower Third Molar Among Patients Attending the Polyclinic, Faculty of Dentistry, IIUM

Nazih Shaaban Mustafa, Muhannad Ali Kashmoola, Omar Abduljabbar Abdulqader,

Fatin Bazlina bt Kamarulzaman Hassan, Nur Diyana bt Ramli

Pages 1463-1467

**CLINICAL ARTICLE** 

38. Caries Experience in People with Down Syndrome Aged 14 Years and Older in SLB C Jakarta Claudia Isabella, Margaretha Suharsini, Mochamad Fahlevi Rizal Pages 1468-1473

**CLINICAL ARTICLE** 

39. Detection of Bacteria in the Dental Plaque in Children with Down Syndrome Vlorë Hysenaj Cakolli, Sefedin Muçaj, Alberto Benedetti, Valë Hysenaj Hoxha Pages 1474-1480





### **Kepository Universitas Jember**Journal of International Dental and Medical Research / ISSN: 1309-100X

### **TABLE OF CONTENTS / 2019; 12 (4)**

**CLINICAL ARTICLE** 

40. Patient Satisfaction Level toward Conservative Dentistry Treatment in a Dental Hospital in Jakarta Indonesia

Naryndra Nastiti, Endang Suprastiwi, Ike Dwi Maharti Pages 1481-1486

**CLINICAL ARTICLE** 

41. Oral Health and Nutritional Status in Relation to Intelligence Quotient (IQ) of Children in Baghdad Zainab Juma Jafar

Pages 1487-1491

**CLINICAL ARTICLE** 

42. Patient Satisfaction with Types of Complete Denture: A Study Using Validated Indonesian Version of Patient's Denture Assessment (PDA-ID) – A Pilot Study

Asri Diah Sastrawijaya, Lindawati Soetanto Kusdhany, Farisza Gita Pages 1492-1498

**CLINICAL ARTICLE** 

43. Orthodontic Treatment Stability Assessment of Maxillary Arch Using Passive Self-Ligating and Conventional Brackets System in Adults Via Digital Calliper and Digital Dental Models: A Randomized Controlled Trial

Norma Ab Rahman, Fazal Shahid, Basaruddin Ahmad, Mang Chek Wey, Siti Adibah Othman Pages 1499-1506

**CLINICAL ARTICLE** 

44. Comparison of the Educational Effect of Two and Three Dimensional Books on Dental Anxiety in Children With Hearing Impairment (Aged 7–9 Years)

Eva Fauziah, Selvyra Rachmawati, Aprillia Puspita Rachmadani, Cahyanti Wydiastuti Susilo Pages 1507-1510

**CLINICAL ARTICLE** 

45. The Consistency of Case Selection in an Integrated Student Clinic of a Malaysian Dental School Fouad Hussain-AL Bayaty, Nik Zarina Nik Mahmood, Izyan Hazwani Baharuddin, Aminda Faizura Omar Pages 1511-1515

**CLINICAL ARTICLE** 

**46.** Oral Sexual Behavior and Oral Hygiene Effects on the Syphilis Incidence in MSM Population Rani Handayani, Gus Permana Subita, Masita Mandasari, Febrina Rahmayanti, Anandina Irmagita Soegyanto Pages 1516-1521

**CLINICAL ARTICLE** 

47. Identification of the Predominant Oral Microbiome in Pericoronitis

Ainaa Liyana Azemi, Siti Noor Adnalizawati Adnan, Rohazila Mohamad Hanafiah, John Chong Keat Hon, Ahmad Dzulfikar Samsudin, Azmiza Syawani Jasni Pages 1522-1526

**CLINICAL ARTICLE** 

**48.** Smoking Habits of Outpatients at the Dental Hospital Faculty of Dentistry Universitas Indonesia Gus Permana Subita, Salsabila Raihana Radian, Febrina Rahmayanti Pages 1527-1532

**CLINICAL ARTICLE** 

**49.** A Randomized Controlled Trial on the Efficacy of Two Types of Manual Toothbrushes in Patients with Fixed Appliances

Zurairah Ibrahim, Syiral Mastura Abdullah, Azrul Hafiz Abdul Aziz, Ainuddin Yushar Yusof, Diana Md Zahid, Rohaya Megat Abdul Wahab

Pages 1533-1539





### **TABLE OF CONTENTS / 2019; 12 (4)**

**CLINICAL ARTICLE** 

50. Comparison of the Masticatory Performance in Mixing and Comminuting Food in Complete Denture Wearers

Titus Dermawan, Gabriella Nasseri, Farisza Gita, Nina Ariani, Pinta Marito, Takahiro Ono,

Lindawati S. Kusdhany

Pages 1540-1547

**CLINICAL ARTICLE** 

51. The effects of Audio-Visual Distraction Techniques on dental treatment anxiety during local anaesthetic procedures in children

Shubham Shekhar

Pages 1548-1554

**CLINICAL ARTICLE** 

52. Evaluating Masticatory Performance of Removable Partial Denture Wearers Using Color-Changeable Chewing Gum and Gummy Jelly

Gabriella Nasseri, Titus Dermawan, Pinta Marito, Nina Ariani, Takahiro Ono, Lindawati Kusdhany,

Farisza Gita

Pages 1555-1562

**CLINICAL ARTICLE** 

53. Role of Body Composition on the Eruption Time of First Permanent Molars Dwi Prijatmoko, Fakhirotus Zakiyah Pages 1563-1567

CLINICAL ARTICLE

**54.** Oral Lesions in Patients with Tuberculosis: A Cross-Sectional Study
Reiska Kumala Bakti, Priyo Hadi, Bagus Soebadi, Diah Savitri Ernawati, Ni Made Mertaniasih
Pages 1568-1572

**CLINICAL ARTICLE** 

55. Salivary Human Beta Defensin-1 Level and Oral Health Status of Tobacco Smokers Febrina Rahmayanti, Yuniardini S. Wimardhani, Rahmatullah Irfani Pages 1573-1576

**CLINICAL ARTICLE** 

56. Oral Health and Subjective Complaint of Oral Dryness of Methadone User at Jakarta Drug Dependence Hospital - Indonesia

Mohammad Reza, Gus Permana Subita, Siti Aliyah Pradono

Pages 1577-1584

**CLINICAL ARTICLE** 

57. Pattern of the Medical Conditions of Patients in the Dental Hospital of Faculty of Dentistry, Universitas Indonesia

Pramita Putri Pertiwi, Indriasti Indah Wardhany, Anandina Irmagita Soegyanto,

Yuniardini Septorini Wimardhani

Pages 1585-1590

CLINICAL ARTICLE

58. Trans Cultural Adaptation and Validation Indonesia Version of Early Childhood Oral Health Impact Scale (I-ECOHIS)

Poppy Andriany, Sondang Pintauli, Rahayu Lubis, Anton Rahardjo Pages 1591-1596

**CASE REPORT** 

**59.** Granulomatosis with polyangiits associated with alveolar bone loss – Case presentation Zana Sllamniku-Dalipi, Fatmir Dragidella, Shefqet Mrasori, Metush Disha, Kastriot Meqa, Visar Bunjaku Pages 1597-1600





### **TABLE OF CONTENTS / 2019; 12 (4)**

**CASE REPORT** 

60. Frenectomy using Two Clamps Technique: A Case Report

Arni Irawaty Djais, Fuad Husain Akbar, Mardiana Adam, Sri Oktawati, Hasanuddin Tahir, Asdar Gani, Supiaty, Muliati Yunus, Dwi Putri Wulansari, Nur Indah Sari

Pages 1601-1605

**CASE REPORT** 

61. Applications of PEEK in Implant Retained Finger Prosthesis

Pokpong Amornvit, Dinesh Rokaya, Sasiwimol Sanohkan Pages 1606-1609

**CASE REPORT** 

62. Management of Varicella Zoster and Ulcer Manifestation in the Oral Cavity of a 5-years-old Patient Sri Hernawati, Sulistiyani

Pages 1610-1612

**REVIEW** 

**63.** Cone Beamed Computerized Dental Tomography in Dentistry Ebru Akleyin, Myroslav Goncharuk-Khomyn

Pages 1613-1617

**REVIEW** 

**64.** Polymerization of Resin-Based Composites Restoration: A Literature Review Maria Tanumihardja, Shinta Andries, Rehatta Yongki Pages 1618-1625

REVIEW

65. Clinical Applications and Outcomes of non-resorbable Polytetrafluoroethylene (PTFE) Membranes in Guided Bone Regeneration: Review

Nilminie Rathnayake, Branko Trajkovski, Betul Rahman, Gregor-Georg Zafiropoulos Pages 1626-1635

REVIEW

66. Treatment of Generalized Aggressive Periodontitis with Guided Tissue Regeneration and Bone Grafting: A Systematic Review

Mardiana Adam, Sari Utami, Sri Oktawati, Asdar Gani, Harun Achmad Pages 1636-1639

**REVIEW** 

67. Fixed Partial Dental Prosthesis in Patient with Alveolar Bone Loss: A Systematic Review Steven Winarto, Edwina Lesal, Andi Adytha Mutiah Itte Rusiaty, Nur Intang, Ike Damayanti Habar Pages 1640-1643

#### **MEDICINE**

**EXPERIMENTAL ARTICLE** 

68. Endometrial ανβ3 Integrin Expression in Macaca nemestrina Endometrium after Gonadotrophin Administration for Controlled Ovarian Hyperstimulation

Nurhuda Sahar, Ichramsyah A. Rachman, R Muharram, Nuryati Chairani Siregar, Kusmardi Kusmardi, Ninik Mudjihartini, Andhea Debby Pradhita, Rosalina Thuffi Pages 1644-1651

**EXPERIMENTAL ARTICLE** 

69. 900 MHz Radiofrequency Radiation Has Potential to Increase the Expression of rno-miR-145-5p in Brain

Suleyman Dasdag, Mehmet Emin Erdal, Nurten Erdal, Bahar Tasdelen, Mehmet Tughan Kiziltug, Korkut Yegin, Mehmet Zulkuf Akdag Pages 1652-1658

J Int Dent Med Res





### ernational Dental and Medical Research / ISSN: 1309-100X

### **TABLE OF CONTENTS / 2019; 12 (4)**

**EXPERIMENTAL ARTICLE** 

70. The Potential of Camellia sinensis Extract to Prevent HIV/AIDS Transmission Risk Through the Inhibition of Syncytium, GP120, and GP41 Formation

Retno Pudji Rahayu, Prihartini Widiyanti, Djoko Agus Purwanto Pages 1659-1664

**EXPERIMENTAL ARTICLE** 

71. The Effects of Progesterone Administration in Mice During Pregnancy on Ovarian Development and **Anogenital Distance of the Offspring** 

Najat A. Mohammad, Mohammad O. Selman, Nahla Al-Bakri, Enas I. Matloupe, Imad M. Al-Ani, Ghasak Ghazi Faisal, Azhar M. Suhail Pages 1665-1670

**CLINICAL ARTICLE** 

72. Prevalence of Physical Activity and its Association with Body Mass Index Among Late Adolescents in Kuantan, Malaysia

Nurjasmine Aida Jamani, Abdul Hadi Said, Karimah Hanim Abd Aziz, Mohd Aizuddin Abd Rahman Pages 1671-1675

**CLINICAL ARTICLE** 

73. Basic Long-Term Care Training for Informal Caregivers by the EPA Returnees and Local Trainers in Depok City, West Java, Indonesia

Dinni Agustin, Susiana Nugraha, Tri Suratmi, Fajar Susanti, Yuniardini Wimardhani, Tri Budi W. Rahardjo Pages 1676-1680

CLINICAL ARTICLE

74. Education Strategies for Preventing Zoonotic Disease Transmission Among Breeders, Traders, and Slaughter House Workers

Evi Martha, Nurhalina Sari, Andham Dewi, Shinta Normala Pages 1681-1685

**CLINICAL ARTICLE** 

75. Association between XRCC3 Gene Polymorphism and the Risk of Head and Neck Squamous Cell

Listyowati, Amanda Viola, Yunardi Hanafi Midoen, Ferry Pergamus Gultom, Dwi Anita Suryandari, Elza Ibrahim Auerkari Pages 1686-1689

**CASE REPORT** 

76. Need for Integrated Health Services for People with Schizophrenia and Cardiometabolic Risk: A Case Study

Gina Anindyajati, Ivan B Kurniawan, Hervita Diatri Pages 1690-1696













Journal of International Dental and Medical Research ISSN 1309-100X http://www.iidmr.com

Effect of Diabetes during Pregnancy Muhammad Nadhir Alkaff and et al

### **Effect of Diabetes during Pregnancy to Fetal Tooth Germ Growth and Development**

Muhammad Nadhir Alkaff<sup>1</sup>, Mei Syafriadi<sup>1</sup>\*

1. Laboratorium of Oral Pathology, Departement of Biomedical Sciences, Faculty of Dentistry, Jember University, Jember, Indonesia.

#### **Abstract**

Diabetes mellitus is a chronic metabolic disease characterized by hyperglicemia caused by pancreatic insulin production deficiency or ineffectiveness insulin produced. The objective was to determine the effect of fetal tooth germ growth and development disturbance due to diabetic during pregnancy. Five pregnant rats were induced by diabetes using 40 mg/kg b.w streptozotocin intraperitonealy and five pregnant normal rats as a control group. Pregnant rats with blood glucose level ≥ 200 mg/dl considered as diabetes. Blood glucose level was measured before, after induction, and just after birth. One rat offspring sample taken from each pregnant rats using simple random sampling and euthanized on 1st day postnatal. Rat offspring right maxilla taken to observe tooth germ growth and development. Paraffin-embedded tissue cut 4µm in thickness and stained using Haematoxylin-Eosin, Mallory's Trichrome and insulin-like growth factor 1 (IGF-1) Immunohistochemistry staining. Rat offspring who born from diabetic pregnant showed lower body weight which is statistically significant difference and histologically seen delayed of enamel matrix formation, tooth development stages, and also reduced in tooth size compared to control group. Therefore, seems different of IGF-1 expression in inner enamel epithelium tooth germ between two groups. Rat offspring who born from diabetic pregnant had tooth germ growth and development disturbance.

Experimental article (J Int Dent Med Res 2019; 12(4): 1328-1334)

**Keywords:** Hyperglicemia, Diabetes, Pregnancy, Tooth Germ, Growth, Development. **Received date:** 30 August 2018 **Accept date:** 12 May 2019

#### Introduction

Diabetes Mellitus (DM) is a chronic metabolic disease characterized by hyperglicemia that disturb carbohydrate, protein and lipid metabolism caused by insulin production deficiency or ineffectiveness of the insulin produced. Prevalence of DM increased per year worldwide exhibited the most increase in countries with emerging economy. This increase on DM prevalence due to urbanization and economic progress in emerging economy country. Diabetes during pregnancy, also called gestational diabetes mellitus (GDM) can cause some negative effect to fetal tooth germ growth and development.

\*Corresponding author:

Mei Syafriadi

Laboratorium of Oral Pathology, Departement of Biomedical Sciences

Faculty of Dentistry, Jember University,

Jember, Indonesia.

E-mail: didiriadihsb@gmail.com

Diabetic hyperglicemia can promote reactive oxygen species (ROS) formation and develop oxidative stress that can cause damage to cellular lipids, protein, DNA and disturb normal cell function.<sup>3</sup> In diabetic hyperglicemia growth hormone (GH) levels are raised while insulin-like Growth factor-1 (IGF-1) levels are reduced.<sup>4</sup> Low levels of IGF-1 cause tooth germ growth and development disturbance, because IGF-1 has important role for cell longevity, protein synthesis, cell proliferation, decrease oxidative stress, and prevent cell death.<sup>5, 6</sup>

#### **Materials and Methods**

This study was experimental laboratories with the post-test only control group design. Ten wistar rat offspring (postnatal day-1) *Rattus norvegicus* from 10 different pregnant rats has been selected by using simple random sampling. Pregnant rats used for this study were about 13<sup>th</sup> day of pregnancy and were physically healthy with criteria of normal eyes, movement, behavior and good appetite feeding. All samples used for this study were divided to two group which are group 1 (control group) consist of 5 rats offspring

born from pregnant rats with normal blood glucose level (BGL) and Group 2 (diabetes group) consist of 5 rats offspring born from diabetic pregnant rats induced by streptozotocin (STZ) 40 mg/kg body weight intraperitoneally.

Glucose level of Pregnant rats measured by glucometer taken from tail lateral vein before diabetes induction ( $13^{th}$  day of pregnancy), one day after induction, every 2 days and just after birth. Pregnant rats with BGL  $\geq$  200 mg/dl were considered as diabetes group<sup>7</sup>. Rat offspring body weight measured before euthanasia on  $1^{st}$  day postnatal.

All right maxilla of rat offspring samples taken and decalcified to prepare paraffinembedded tissue processing. Each tissue samples cuted 4µm in thickness as many three slides for haematoxylin-Eosin (HE), Mallory's Trichrome and insulin-like growth factor 1 (IGF-1) Immunohistochemistry staining. All Histological staining observe under light microscope 100x and 400x magnification to see tooth development stage and size measuring by HE staining, observing enamel matrix formation by mallory's trichrome, and IGF-1 expression by Immunohisto-chemistry staining. Histo-morphological size of tooth germ of each samples measured 3 times by two observer using Image Raster application. Measuring tooth germ size performed at convex point of mesial inner enamel epithelium (IEE) to distal IEE to determine tooth germ size in-width, at servical to occlusal IEE to determine tooth size in-length and from occlusal IEE to occlusal OEE to determine stellate reticulum of tooth germ inthickness, IGF-1 expression was calculate in IEE and dental papilla in 3 field of view (FOV) were 1/3 distal, 1/3 center, and 1/3 mesial of first molar germ meanwhile IGF-1 expression interpreted by using ImmunoRatio web based application to count immuno-positive cells. All data statistical analyzed using Mann-Whitney if did not homogeneity and abnormal distribution and One Way Anova for homogeneity and normal distribution data.

#### **Results**

Group 2 (diabetes group) showed increasing BGL from  $91\pm13.6$  mg/dl to  $410\pm67.5$  mg/dl after diabetes induction and after delivery reduced to  $271\pm66.9$  mg/dl it is mean all the pregnant samples still in hyperglicemia condition ( $\geq 200$  mg/dl). Therefore group 1 (control group),

the BGL seem slightly increased after delivery from 91 ± 11.3 mg/dl to 93 ± 14.8 mg/dl (Table 1).

Sample	Before STZ Induction (13 <sup>th</sup> day of pregnancy)	After STZ Induction (14 <sup>th</sup> day of pregnancy)	After Delivery		
C1	76 mg/dl	-	90 mg/dl		
C2	83 mg/dl	-	107 mg/dl		
C3	94 mg/dl	-	103 mg/dl		
C4	105 mg/dl	-	94 mg/dl		
C5	95 mg/dl	-	69 mg/dl		
$\overline{X}$	91±11.3 mg/dl	-	93±14.8 mg/dl		
D1	105 mg/dl	377 mg/dl	246 mg/dl		
D2	82 mg/dl	461 mg/dl	333 mg/dl		
D3	89 mg/dl	404 mg/dl	223 mg/dl		
D4	72 mg/dl	319 mg/dl	201 mg/dl		
D5	108 mg/dl	489 mg/dl	350 mg/dl		
$\overline{X}$	91±13.6 mg/dl	410±67.5 mg/dl	271±66.9 mg/dl		

**Table 1.** The Green Tea Extract Ability in Binding gp120 and gp41.

Increasing of BGL in group 2 impact to rat offspring average body weight compared to group 1 (control) that was 5 gr and 6 gr body weight consecutively. Statistical test showed there was significance difference between two group (p < 0.05) It is mean that rat offspring who delivery from diabetic pregnant rat had lower body weight than normal pregnant rat (Table 2).

Based on histological of tooth development showed that diabetes group had tooth development delay compared to control group. At Control group the first molar tooth germ had been shown advance bell stage in each sample, while diabetes group almost all samples seem bell stages, one sample still in bud stage of tooth development (Figure 1A).

According to histo-morphological tooth size, showed there was reducing tooth germ size both in-width and in-length of diabetes group compared to control group (Table 3) and statistically it was significant different (p < 0.05) meanwhile the thickness of tooth germ stellate reticulum showed no significant different seem between two group. Groups (p > 0.05).

Sample	Body Weight	$\overline{X}$
C1	6 gr	
C2	7 gr	
C3	6 gr	6 gr
C4	6 gr	
C5	7 gr	
D1	4 gr	
D2	5 gr	
D3	5 gr	5 gr
D4	5 gr	
D5	5 gr	

**Table 2.** Rat Offspring Body Weight of Control (C) and Diabetes (D) group.

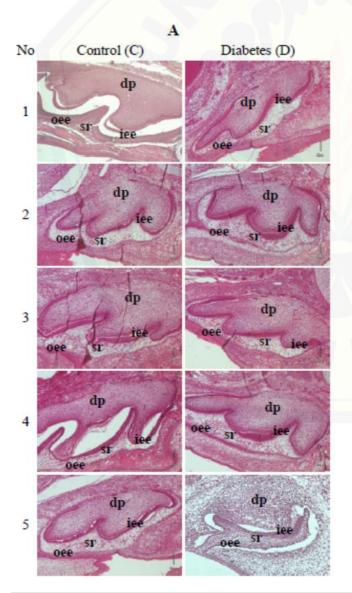

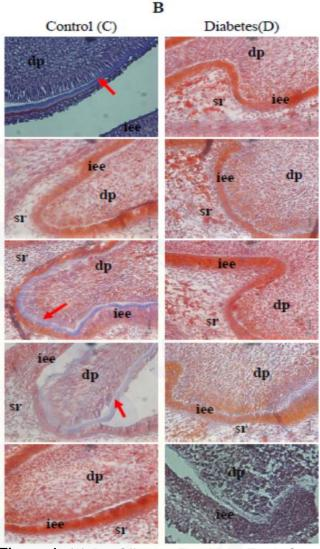

Figure 1. (A) Rat Offspring First Molar Tooth Germ Morphology Stained by HE 100x Magnification Showed Bell-like Shape Morphology in Each Sample of Control Group (C1, C2, C3, C4, C5),and in Sample (D1, D2, D3, D4) of Diabetes Group, Also Showed Cap-like Shape Morphology in Sample (D5) of Diabetes Group; (B) Mallory's Trichrome Staining 400x Magnification. Enamel Matrix was Formed (Red Arrow) in Control Group (C1, C3, C4) and Not Yet Formed in Diabetes Group. dp, Dental Papilla; iee, Inner Enamel Epithelium; oee, Outer Enamel Epithelium; sr, Stellate Reticulum.

Formation and mineralization of tooth germ enamel matrix in diabetes group also seem delayed compared to control group. Enamel matrix was formed and also mineralization had been done in almost of samples (C1, C3, C4) in control group even thought, 2 samples still not present matrix enamel, while all samples in diabetes group showed matrix and mineralization enamel not performed yet (Figure 1B), therefore that happen impact to tooth germ size.

	C1	C2	СЗ	C4	C5	$\overline{X}$	D1	D2	D3	D4	D5	$\overline{X}$	Р
Mesio-Distal													
IEE to IEE*	701.9	563.5	699.2	828.8	598.1	678.3±104	506.6	480.5	581.1	587.7	246.1	480.4±138.9	0.033
Cervical-Oclusal IEE*	336.5	354.8	271.9	317.3	209.6	298.0±58.2	127.6	165.4	227.2	265.6	147.9	186.7±57.7	0.016
IEE to OEE	35.3	59.7	75.5	63.3	86.6	64.08±19.3	61.7	57.9	64.5	71.2	42.2	59.5±10.8	0.065

**Table 3.** Rat Offspring Tooth Size Measurement (µm).

	IGF-1 Expression in IEE	$\overline{X}$	IGF-1 Expression in Dental Papilla	$\overline{X}$
C1	97.90%		85.70%	
C2	100%		17.53%	
C3	54.45%	87.90±19.3%	15.00%	31.77±30.4%
C4	98.85%		15.70%	
C5	88.30%		24.90%	
D1	53.10%		10.30%	
D2	77.10%		13.76%	
D3	23.95%	61.56±28.2%	67.00%	32.66±28.6%
D4	54.70%		11.53%	
D5	98.95%		60.70%	
		p = 0.175		p = 0.347

**Table 4.** IGF-1 expression in IEE and dental papilla of control (C) and diabetes (D) group interpreted by ImmunoRatio web based application.

Rat offspring delivered from diabetes group had lower IEE pregnancy IGF-1 expression percentage compared to control group, otherwise IGF-1 expression in dental papilla slightly higher than control group (Figure 2). However statistically no significantly different between IGF-1 expression percentage both in IEE and dental papilla in those group (p > 0.05). The average of IEE IGF-1 expression in control group was 87.90 ± 19.3%, while diabetes group expression was average 61.56 ± 28.2% and average of IGF-1 expression at dental papilla was 31.77 ± 30.4% in control and 32.65 ± 28.6% in diabetes group (Table 4).

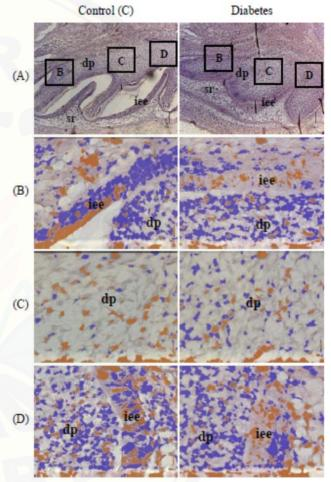

**Figure 2.** IGF-1 Immunohistochemistry staining 100x magnification, 1000x magnification in 1<sup>st</sup> FOV, 1000x magnification in 2<sup>nd</sup> FOV and 1000x magnification in 3<sup>rd</sup> FOV showed IGF-1 expression in IEE and dental papilla was brown colored. dp, dental papilla; iee, inner enamel epithelium; oee, outer enamel epithelium; sr, stellate reticulum.

Journal of International Dental and Medical Research ISSN 1309-100X

Effect of Diabetes during Pregnancy Muhammad Nadhir Alkaff and et al

#### **Discussion**

Increasing BGL in diabetes group caused insulin secretion disturbance by carbohydrate metabolism disturbance and hyperglycemia. Diabetes group pregnant rats insulin secretion disturbance were cause by STZ induction that comes from Streptomyces achromogenes which is toxic to islet langerhans β cell of pancreatic gland. STZ was commonly used for islets of langerhans cancer treatment and to make hyperglycemia condition on experimental animals during medical research.<sup>8,9</sup> STZ causes pancreas β cell damaging by DNA methylation, also decreasing NAD+ and free radicals producting, it had been effect to decreasing insulin secretion. By using STZ agent in this experimental also showed increasing BGL until +410 mg/dl at 1st day after induction and all samples was hyperglycemia condition until 1st day postnatal, even thought, all samples in diabetic group BGL decrease after delivery but it still higher than normal BGL (>200 mg/dl). STZ could destroy pancreas β cells in the beginning but the cells have good regeneration capability.8 That way in this study showed BGL decreasing from 1<sup>st</sup> day induction until 1st day delivery.

Rat offspring who born form diabetes pregnant group had lower body weight compared to control group and that difference of the body weight statistically significance difference between two groups. This result prove that hyperglycemia during pregnancy has significance effect to rat offspring body growth and development. Giavini et al. and Soldado & Harrera also reported that diabetes during pregnancy caused fetal hypoinsulinemia to rat offspring led to fetus glucose metabolism disturbance and fetus malnutrition. <sup>10,11</sup>

Damaging pregnant rat pancreas β cell that diabetic hyperglycemia increasing fetus BGL by maternal blood transfer through placenta resulting fetus pancreas  $\beta$  cell become actively and bigger (hypertrophy) to compensate and blood fetal hyperglycemia. Fetus pancreas β cell adaptation to high BGL lead to over produce and secret insulin those it caused hyperinsulinemia, that hyperactivity of pancreas β cell producing insulin just temporary and can cause pancreas  $\beta$  cell which were not fully develop exhausted and damaged. Exhausting and damaging Fetus pancreas β cells lastly causes hypoinsulinemia and decrease on rat offspring body weight.<sup>12</sup>

Histological appearance of diabetes group rat offspring first molar in this study showed growth and development disturbance, such as delayed stages of tooth development might cause delayed proliferation and differentiation ameloblast cells and resulted delay enamel matrix formation. Those happen may explain that hyperglycemia that occurred during pregnancy caused fetal  $\beta$  cells pancreas defect sequentially decrease insulin level in fetal lead to decrease glucose transporter 1 (GLUT1) and glucose transporter 4 (GLUT4) receptors on bone including at tooth development and muscle tissue but opposite that on the vital organ such as brain occur increasing of GLUT1 because that tissue need more nutrition due to brain activity cells. 13, 14 Yonemochi et al. study was showed that GLUT1 important role in tooth growth and development, because GLUT1 was protein that needed to transport glucose as primary nutrition for developing and size determine fetus tooth germ.<sup>15</sup>

Rat offspring tooth germ growth and development disturbance of diabetes group also caused by increased of oxidative stress due to hyperglycemia. Increasing on oxidative stress may cause damage to cellular lipid, protein and DNA, also disturb normal function of cell such as tooth germ cells.<sup>16</sup>

Increasing of oxidative stress in hyperglicaemia by lipid and protein glycation process pathway which results increasing of AGEs production. AGEs product produced by Maillard reactions which is characterize by of alkylated present the amino acids, fluorescence residues, intra molecular and inter molecular cross linkage. AGEs has significance roles of diabetes complication, both intracellular AGEs and extracellular AGEs. Interaction between **AGE** and **RAGE** will increase production intracellular ROS and caused increase on oxidative stress.17 In other way oxidative stress in hyperglicaemia resulted from polyol and protein kinase C pathway activation that leads decreasing of NADPH and increasing oxidative stress.

Normally most of intracellular glucose metabolism by phosphorylation and glycolysis pathway, however under hyperglicaemia condition glucose had been converted to sorbitol by aldose reductase. Intracellular osmolarity will increase due to increasing in intracellular sorbitol and was responsible for NADPH decrease and increase in oxidative stress. 18,19

Journal of International Dental and Medical Research ISSN 1309-100X

Effect of Diabetes during Pregnancy Muhammad Nadhir Alkaff and et al

Severe tooth growth and germ development disturbance showed in diabetes group sample D5 which was still in cap stage on day 1 post-natal. It happen occurred because sample D5 delivered form maternal pregnant rat who had highest BGL compare to other maternal pregnant rat in the same group. This severe hyperglicaemia causes severe oxidative stress and fetus malnutrition. Severe hyperglycaemia as an indicator of body incapability to metabolize carbohydrate, that really important for tooth germ growth and development.20

Delayed of tooth germ growth and development also influenced by IGF-1 that was important to tooth germ growth and development. Bio-cellular activity of IGF-1 can maintain cell longevity by prevent cell apoptosis and promote cell proliferation by Akt pathway that activate 3 main protein which were mTORC1, FOXO and GSK3. Activation of mTORC1 promote protein synthesis, while activation of FOXO and GSK 3 inhibit protein degradation and apoptosis. IGF-1 also has important role in protein synthesis for bone matrix formation and determine body composition. Increasing of growth hormone (GH) and decreased of IGF-1 in blood circulation happened under hyperglicaemia diabetic condition that caused by hypoinsulinemia. As known that insulin is essentially needed for hepar organ to secrete IGF-1<sup>21</sup>. It was been proved in this study IGF-1 expression were lower in rat offspring tooth germ IEE who born from diabetic group.

Low of IGF-1 expression in IEE tooth germ derived from hyperglicaemia of maternal pregnant rats to her fetus through plasenta lead to fetal hipoinsulinemia also hyperglicaemia condition stimulate increasing GH circulation, both of them cause insensitive of hepar organ to GH. Growth hormones can't interact with GH receptors that effect to inhibiting of IGF-1 secretion.<sup>21</sup> IGF-1 secreting by hepar is really affected by GH, nutrition, BGL, physical activity, stress, age and gender.<sup>22</sup>

Expression of IGF-1 in dental papilla rat offspring tooth germ in diabetes group slightly higher than control group even though it was statistically not significant. It perhaps caused by IGF-1R in dental papilla rat offspring tooth germ cells in control group less than diabetic group due to their differentiation and maturation of dental papilla mesenchymal cells, so IGF-1R expression in control group was weaker. Normally, IGF-1R expression is reduce according

to increasing of differentiation and maturation of dental papilla mesenchymal cells, meanwhile IGF-1R expression in IEE of rat offspring tooth germ is not affected by differentiation and maturation. IGF-1R expression in IEE same strong expression in early and advance stage of germ growth development.<sup>23</sup> In this study we found that IGF-1 expression in IEE weaker than in dental papilla in tooth germ of rat offspring had been born from diabetes group may perhaps effect of hipoinsulinemia.

Atreja *et al.*, 2012 reported that IGF-1 plays an important role in GH bio-cellular activity. GH deficiency was well known has negative effect to tooth growth and development. GH deficiency can cause delayed tooth eruption and tooth apical shorten. GH deficiency also can disturb dental hard tissue matrix formation leads to amelogenesis imperfecta and in rare case GH deficiency can cause tooth agenesis.<sup>24</sup> According to Litsas, 2015 reports that reducing of IGF-1 levels can cause reduction in mesio-distal of tooth size.<sup>25</sup> It is same to this study that rat offspring tooth germ size born from diabetic group had small size compare to control group in width (mesio-distal) and length (cervico-occlusal).

#### Conclusion

Rat offspring who born from diabetic pregnant had lower body weight and had tooth germ growth and development disturbance, such as tooth size reduction, delayed of differentiation and maturation (stages) that lead to delayed of enamel matrix formation. Rat offspring who born from diabetic pregnant also had low IGF-1 expression on IEE due to fetal hipoinsulinemia.

### **Acknowledgements**

This study was supported by oral pathology laboratorium, Biomedical Sciences, Faculty of Dentistry, Jember University, Indonesia. Thanks full for all department member.

#### **Conflict of Interest**

The authors declare that there is no conflict of interest regarding the publication of this article.

Journal of International Dental and Medical Research ISSN 1309-100X

Effect of Diabetes during Pregnancy Muhammad Nadhir Alkaff and et al

### References

- Soegondo S. Comprehensive Therapy for Diabetes Melitus. Jakarta: Medical faculty of Indonesian University press 2015;3-10.
- Sheriff S, Sumpio BE. Economic Development and Diabetes Prevalence in MENA Countries: Egypt and Saudi Arabia Comparison. World J Diabetes 2015;6(2):304-11.
- Ullah A, Khan A, Khan I. Diabetes Mellitus and Oxidative Stress-A Concise Review. Saudi Pharm J 2016;24(5):547-53.
- Shi GJ, Shi GR, Zhou Jy, et al. Involvement of Growth Factors in Diabetes Mellitus and Its Complications: A General Review. Biomed Pharmacother 2018;101:510-527.
- Li X, Yao J, Wu J, Du X, Jing W, Liu L. Roles of PRF and IGF-1 in Promoting Alveolar Osteoblast Growth and Proliferation and Molecular Mechanism. Int J Clin Exp Pathol 2018;11(7):3294-301.
- Alehagen U, Johansson P, Aaseth J, Alexander J, Brismar K. Increase in Insulin-Like Growth Factor 1 (IGF-1) and Insulin-Like Growth Factor Binding Protein 1 After Supplementation with Selenium and Coenzyme Q10: A Prospective Randomized Double-Blind Placebo-Controlled Trial Among Elderly Swedish Citizen. PLoS ONE 2017;12(6):e0178614.
- Qinna NA, Badwan AA. Impact of Streptozotocin on Altering Normal Glucose Homeostasis During Insulin Testing in Diabetic Rats Compared to Normoglycemic Rats. Drug Des Devel 2015;9:2515-25.
- Gheibi S, Kashfi K, Ghasemi A. A Practical Guide for Induction of Type-2 Diabetes in Rat: Incorporating a High-Fat Diet and Streptozotocin. Biomed Pharmacother 2017;95:605-13.
- Furman BL. Streptozotocin-Induced Diabetic Models in Mice and Rats. Current Protoc Pharmaco 2015;70(1):1-20.
- Soldado IL, Herrera E. Different Diabetogenic Response to Moderate Doses of Streptozotocin in Pregnant Rats and Its Long-Term Consequences in the Offspring. Exp Diab Res 2003;4:107-18.
- Giavini E, Broccia ML, Prati M, Roversi GD, Vismara C. Effects of Streptozotocin-Induced Diabetes on Fetal Development of the Rat. Teratology 1986;34(1):81-8.
- Murphy H, Finer S. Gestational Diabetes Mellitus and the Offspring-Jack and Jill are Different Still. Diabetes Care 2015;38(3):345-6.
- Polin RA, Abman SH, Rowitch D, Benitz WE. Fetal and Neonatal Physiology 5th Edition. Canada: Elsevier 2017;390-436.
- Prasad S, Sajja RK, Naik P, Cucullo L. Diabetes Mellitus and Blood-Brain Barrier Dysfunction: An Overview. J Pharmacovigilance 2014;2(2):125.
- Yonemochi HI, Nakatomi M, Harada H, Takata H, Baba O, Ohshima H. Glucose Uptake Mediated by Glucose Transporter 1 is Essential for early tooth Morphogenesis and Size Determination of Murine Molars. Els Dev Biol 2011;363:52-61.
- Newsholme P, Cruzat VF, Keane KN, Carlessi R, de Bittencourt PIJr. Molecular Mechanism of ROS Production and Oxidative Stress in Diabetes. Biochem J 2016;473(24):4527-50
- Rhee SY, Kim YS. The Role of Advanced Glycation End Products in Diabetic Vascular Complications. Diabetes Metab J 2017;42:188-95.
- Methebula SD. Polyol Pathway: A Posible Mechanism of Diabetes Complication in The Eye. Afr Vis Eye Health 2015;74(1):13-7.
- Volpe CMO, Villar-Delfino PH, Anjos PMFD, Nogueira-Machado JA. Cellular Death, Reactive Oxygen Species (ROS) and Diabetic Complications. Cell Death Dissease 2018;9:119.
- Gouncalves LA, Boldrini SC, Capote TSO, Binotti CB, Azzeredo RA, Martini DT. Structural and Ultra-structural Features of the First Mandibular Molar of Young Rats Submitted to Pre and Post Natal Protein Deficiencies. Open Dent J 2009;3:125-31.
- Nicholls AR, Holt RI. Growth Hormone and Insulin-Like Growth Factor-1. Front Horm Res 2016;47:101-14.

- Wulan KIGA, Hidayati AN, Sukanto H. Insulin-like Growth Factor-1 (IGF-1) Serum level Profile on Patient with Acne Vulgaris. Periodical of Dermatology and Venereology 2016;28(2):26-34.
- Kero D, Cigic L, Mikic MI, et al. Involvement of IGF-2, IGF-1R, IGF-2R and PTEN in Developmental of Human Tooth Germ–an Immunohistochemical Study. Organogenesis 2016;12(3):152-67.
- Atreja G, Atreja SH, Jain N, Sukhija U. Oral Manifestation in Growth Hormone Disorders. Indian J Endocrinol Metab 2012;16(3):381-3.
- Litsas G. Growth Hormone and Craniofacial Tissues. An Update. Open Dent J 2015;9:1-8.

